

Intrathecal Contrast-Enhanced Magnetic Resonance Imaging of Cerebrospinal Fluid Dynamics and Glymphatic Enhancement in Idiopathic Normal Pressure Hydrocephalus

OPEN ACCESS

Edited by:

Madoka Nakajima, Juntendo University, Japan

Reviewed by:

Whitney Freeze, Leiden University Medical Center, Netherlands Diego Iacono, Uniformed Services University of the Health Sciences (USU), United States

*Correspondence:

Per Kristian Eide p.k.eide@medisin.uio.no

Specialty section:

This article was submitted to Dementia and Neurodegenerative Diseases, a section of the journal Frontiers in Neurology

> Received: 18 January 2022 Accepted: 10 March 2022 Published: 06 April 2022

Citation:

Eide PK, Lashkarivand A, Hagen-Kersten ÅA, Gjertsen Ø, Nedregaard B, Sletteberg R, Løvland G, Vatnehol SAS, Pripp AH, Valnes LM and Ringstad G (2022) Intrathecal Contrast-Enhanced Magnetic Resonance Imaging of Cerebrospinal Fluid Dynamics and Glymphatic Enhancement in Idiopathic Normal Pressure Hydrocephalus. Front. Neurol. 13:857328. doi: 10.3389/fneur.2022.857328 Per Kristian Eide^{1,2*}, Aslan Lashkarivand^{1,2}, Åsmund Aleksander Hagen-Kersten³, Øivind Gjertsen³, Bård Nedregaard³, Ruth Sletteberg³, Grethe Løvland⁴, Svein Are Sirirud Vatnehol^{4,5}, Are Hugo Pripp^{6,7}, Lars Magnus Valnes¹ and Geir Ringstad^{3,8}

¹ Department of Neurosurgery, Oslo University Hospital-Rikshospitalet, Oslo, Norway, ² Institute of Clinical Medicine, Faculty of Medicine, University of Oslo, Oslo, Norway, ³ Department of Radiology, Oslo University Hospital-Rikshospitalet, Oslo, Norway, ⁴ The Intervention Centre, Oslo University Hospital-Rikshospitalet, Oslo, Norway, ⁵ Institute of Optometry Radiography and Lighting Design, Faculty of Health and Social Sciences, University of South Eastern Norway, Drammen, Norway, ⁶ Oslo Centre of Biostatistics and Epidemiology, Research Support Services, Oslo University Hospital, Oslo, Norway, ⁷ Faculty of Health Sciences, Oslo Metropolitan University, Oslo, Norway, ⁸ Department of Geriatrics and Internal Medicine, Sorlandet Hospital, Arendal, Norway

Idiopathic normal pressure hydrocephalus (iNPH) is a neurodegenerative disease, characterized by cerebrospinal fluid (CSF) flow disturbance. Today, the only available treatment is CSF diversion surgery (shunt surgery). While traditional imaging biomarkers typically assess CSF space anatomy, recently introduced imaging biomarkers of CSF dynamics and glymphatic enhancement, provide imaging of CSF dynamics and thereby more specifically reveal elements of the underlying pathophysiology. The biomarkers address CSF ventricular reflux grade as well as glymphatic enhancement and derive from intrathecal contrast-enhanced MRI. However, the contrast agent serving as CSF tracer is administered off-label. In medicine, the introduction of new diagnostic or therapeutic methods must consider the balance between risk and benefit. To this end, we performed a prospective observational study of 95 patients with iNPH, comparing different intrathecal doses of the MRI contrast agent gadobutrol (0.10, 0.25, and 0.50 mmol, respectively), aiming at the lowest reasonable dose needed to retrieve diagnostic information about the novel MRI biomarkers. The present observations disclosed a dose-dependent enrichment of subarachnoid CSF spaces (cisterna magna, vertex, and velum interpositum) with dose-dependent ventricular reflux of tracer in iNPH, as well as dose-dependent glymphatic tracer enrichment. The association between tracer enrichment in CSF and parenchymal compartments were as well dose-related. Intrathecal gadobutrol in a dose of 0.25 mmol, but not 0.10 mmol, was at 1.5T MRI considered sufficient

for imaging altered CSF dynamics and glymphatic enhancement in iNPH, even though 3T MRI provided better sensitivity. Tracer enrichment in CSF at the vertex and within the cerebral cortex and subcortical white matter was deemed too low for maintaining diagnostic information from a dose of 0.10 mmol. We conclude that reducing the intrathecal dose of gadobutrol from 0.50 to 0.25 mmol gadobutrol improves the safety margin while maintaining the necessary diagnostic information about disturbed CSF homeostasis and glymphatic failure in iNPH.

Keywords: idiopathic normal pressure hydrocephalus, cerebrospinal fluid, glymphatic function, magnetic resonance imaging, intrathecal gadobutrol, imaging biomarkers

INTRODUCTION

Idiopathic normal pressure hydrocephalus (iNPH) is a neurodegenerative disease and a subtype of dementia comprising the symptoms of gait ataxia, urinary incontinence, and cognitive impairment in combination with disturbed cerebrospinal fluid (CSF) homeostasis. Today, the only effective treatment is CSF diversion (shunt) surgery that may improve symptoms, though it remains disputed which should be offered surgery (1). The American-European (2) and Japanese (3) diagnostic criteria are primarily based on the clinical picture and imaging signs of CSF space abnormality where imaging biomarkers address the morphology of the cerebral ventricles. Additionally, the lumbar CSF pressure should be normal to differentiate from other types of hydrocephalus. However, the fulfillment of the clinical and imaging criteria of "probable" or "possible" iNPH does not predict clinical response to shunt surgery (2, 4). To predict whether a symptomatic patient suffers "shunt-responsive iNPH", supplemental tests have included the assessment of clinical response to CSF drainage of short (Tap test) or long (extended lumbar drain) duration, measurements of the CSF pressure change following fluid infusion to the lumbar or ventricular CSF space (infusion tests) or long-term monitoring of static/pulsatile intracranial pressure (ICP) (4-8). Proper patient selection is worthwhile since shunt surgery may be accompanied by lasting symptom improvement in a substantial proportion of patients (9-11).

There is an increasing awareness that iNPH may be a rather common dementia subtype, possibly affecting more than 5% of individuals above 80 years (12, 13). It is a severe brain disease with high 5-year mortality (14, 15). With an aging population, there is a need for biomarkers that more precisely address the underlying pathophysiology. The established anatomic biomarkers Evan's index, callosal angle, and disproportional enlarged subarachnoid space hydrocephalus (DESH) provide morphological information about CSF space anatomy. However, their ability to predict clinical response to CSF diversion surgery remains disputed (16).

Adding to the established imaging biomarkers, we recently proposed functional imaging biomarkers for iNPH disease, based on imaging of CSF redistribution (degree of ventricular reflux), and imaging of CSF and glymphatic enhancement (17, 18). The association between neurodegeneration and impaired clearance of toxic metabolic by-products from CSF and the brain has recently emerged as a possible crucial mechanism behind iNPH disease (18). Furthermore, there is a clear histological overlap between iNPH and Alzheimer's diseases; both are characterized by deposition within the brain of toxic metabolites such as amyloid- β and tau (19, 20). Patients with positive CSF biomarkers of Alzheimer's, e.g., CSF levels of amyloid-ß and tau, responded less to CSF diversion (21). Accordingly, impaired CSF clearance may be of particular significance since there are no known blood-brain-barrier (BBB) transporters for tau, and toxic isoforms of amyloid- β (e.g., pyroglutamate A β , pE3-A β) are primarily removed along extra-vascular pathways (22). The subarachnoid CSF space communicates directly with the brain interstitial space via the perivascular spaces (23, 24). Recently it was proposed that impaired glymphatic clearance of toxic metabolites is a common mechanism for dementia diseases, such as Alzheimer's disease (amyloid-β, tau), and Parkinson's disease $(\alpha$ -synuclein) (25).

The functional imaging biomarkers of CSF dynamics and glymphatic enhancement previously reported by our group (24, 26, 27) require an intrathecal injection of an MRI contrast agent. This may be considered a drawback since MRI contrast agents are used off-label and may be accompanied by neurotoxic effects (28). When new methods are introduced in medicine, there is always a need for determining the balance between risk and benefit to improve the therapeutic index, which also concerns intrathecal MRI contrast agents (29). For intrathecal contrast-enhanced MRI, macrocyclic chelates, e.g., gadobutrol, are preferable as they are more stable than the previous linear contrast agents. Toxic doses have not been reported for intrathecal gadobutrol in doses 1.0 mmol or below (28). We have used intrathecal gadobutrol in a dose of 0.5 mmol with good experience from a safety perspective (30, 31), but we have previously not determined the lowest dose needed to maintain the diagnostic information.

On this background, the present study was undertaken to examine the lowest sufficient dose of intrathecal gadobutrol needed to maintain adequate image quality for clinical assessment of MRI biomarkers of CSF dynamics and glymphatic

Abbreviations: CSF, Cerebrospinal fluid; DESH, Disproportional enlarged subarachnoid space hydrocephalus; GM, Gray matter; iNPH, Idiopathic normal pressure hydrocephalus; ICP, Intracranial pressure; MRI, Magnetic resonance imaging; MTA, Medial temporal atrophy; MMS, Mini-mental state; WM, White matter.

enhancement in patients with iNPH. Secondarily, we questioned the role of these biomarkers in iNPH pathophysiology.

MATERIALS AND METHODS

Approvals and Study Design

The Regional Committee for Medical and Health Research Ethics (REK) of Health Region South-East, Norway (2015/96), The Institutional Review Board of Oslo university hospital (2015/1868), and The National Medicines Agency (15/04932-7) approved the study. Participants were included after written and oral informed consent. The study was conducted according to ethical standards of the Helsinki Declaration of 1975 (and as revised in 1983).

The study design was prospective and observational, primarily comparing MRI biomarkers of CSF dynamics and glymphatic enhancement in patients with iNPH using different doses of intrathecal gadobutrol (Gadovist, Bayer Pharma AG, Berlin, Germany) as CSF tracer, and secondarily comparing how different MRI biomarkers associate.

Patients

The study included consecutive patients with iNPH undergoing intrathecal contrast-enhanced MRI and phase-contrast MRI, as part of their neurosurgical work-up within the Department of Neurosurgery at the Oslo University Hospital-Rikshospitalet, Norway, during the six-year period of October 2015 to October 2021. The patients fulfilled the criteria of "probable" iNPH (or "possible" iNPH if no ICP monitoring was performed in our department), according to the American-European guidelines (2). The severity of symptoms was graded according to previously described iNPH scoring of symptom severity, with scores spanning from worst (=3) to best (=15) scores, assessing the combined severity of gait disturbance, urinary incontinence, and dementia (5, 11). It was beyond the scope of this study to examine how MRI biomarkers predict the outcome of shunt surgery.

MRI

The MRI protocol was standardized, as previously described (24, 27). Sagittal 3D T1-weighted gradient-echo volume scans were obtained using a 3 Tesla (3T) Philips Ingenia MRI scanner (Philips Medical systems, Best, The Netherlands), or a 1.5T Aera Siemens MRI scanner (Siemens Erlangen, Germany). Imaging sequence parameters at 3T were: Repetition time (TR) = 'shortest' (typically 5.1ms), echo time (TE) = 'shortest' (typically 2.3 ms), flip angle (FA) = 8, and voxel size 1 mm³. T1 imaging sequence parameters (T1 MPRAGE) at 1.5T were: TR = 1,900 ms, TE = 2.36 ms and inversion time (TI) = 900 ms, FA = 10 and with voxel size 1 mm³. Equal MRI protocol settings were used at each scanner before (Baseline), and 24 and 48 h after the intrathecal injection of gadobutrol. At 3T, T1 imaging was also carried out after intrathecal contrast administration on Day 1. We first included patients who were examined in a 3T MRI scanner; they received intrathecal gadobutrol in a dose of 0.5 mmol only. Secondly, we included patients who were examined in a 1.5T MRI scanner; they received intrathecal gadobutrol in the alternating doses of 0.10, 0.25, or 0.5 mmol. For logistic reasons, 1.5T imaging at Day 1 after intrathecal gadobutrol was not feasible.

At both 3T and 1.5T, we also obtained 3D T2 fluid-attenuated inversion recovery (FLAIR) scans. The image parameters at 3T were: TR = 4,800 ms, TE = 'shortest' (typically 318 ms), TI = 1,650 ms, with voxel size 1 mm³. Image parameters at 1.5T were: TR = 5,000 ms, TR = 337 ms, TI = 1,600, FA = 120 and with voxel size 1 mm³. In the present study, FLAIR scans were used for assessing Fazeka's grade.

MRI Biomarkers of CSF Dynamics and Glymphatic Enhancement

The MRI biomarkers of CSF flow include two measures:

(a) Estimation of tracer clearance from CSF spaces 24 and 48 h after intrathecal contrast (gadobutrol) administration. For each time point, circular regions of interest (ROIs) were placed on 1 mm thick slices within the CSF of cisterna magna and within a cerebral sulcus underneath the vertex where partial averaging with brain tissue could be avoided, preferably the central sulcus. At the individual level, ROI positions were identical between time points. Measurements were done directly in the hospital Picture archiving and communication system (PACS) (Sectra IDS7, Sectra, Sweden), where each ROI provides the mean T1 signal intensity (in signal units) from the image greyscale. For comparison, we also included the CSF space of the velum interpositum, estimated from FreeSurfer software, which represents an approximately mid-level position between the vertex region and cisterna magna.

(b) We have previously introduced a grading of ventricular reflux of CSF tracer as a marker of pathological CSF redistribution (17, 18). From T1 weighted images, ventricular reflux was graded at 24 h after intrathecal MRI contrast agent administration as follows: Grade 0: No supra-aqueductal reflux. Grade 1: Any sign of transient supra-aqueductal reflux at Day 1. Grade 2: Transient enrichment of lateral ventricles at Day 1. Grade 3: Lasting enrichment of lateral ventricles Day 2 (but not isointense with subarachnoid CSF). Grade 4: Lasting enrichment of lateral ventricles at Day 2 (isointense with subarachnoid CSF). In the current imaging protocol, imaging was not obtainable post-contrast on Day 1 at 1.5T for logistic reasons. This was acceptable as we only consider grades 3–4 on Day 2 indicative of abnormal reflux in iNPH. Therefore, the assessment of grades 1–2 was not examined in this study.

The MRI biomarkers of glymphatic enhancement rely on estimating enrichment of the CSF tracer within extra-vascular brain parenchyma at defined time points after intrathecal CSF tracer administration, as previously described (27). In short, we applied FreeSurfer software (version 6.0) (http://surfer. nmr.mgh.harvard.edu/) for the segmentation, parcellation, and registration/alignment of the longitudinal data, and to determine the tracer-induced increase in T1 signal intensity (32). Using a hybrid watershed/surface deformation procedure (33), non-brain tissue is removed, followed by the segmentation of the subcortical white matter and deep gray matter structures (including the

TABLE 1	Demographic and	clinical information about	the different treatment groups.

	Total material	Intrathecal gadobutrol dosage groups								
			1.5T MRI	3T MRI	Significance					
		0.10 mmol	0.25 mmol	0.50 mmol	0.50 mmol					
N	95	18	25	19	33					
Sex (F/M; N)	36/59	6/12	14/11	7/12	9/24	ns				
Age (years)	71.7 ± 5.8	72.3 ± 5.3	72.3 ± 6.2	71.7 ± 4.4	70.8 ± 6.5	ns				
Body mass index (kg/m ²)	27.3 ± 4.6	27.5 ± 5.3	27.6 ± 5.3	27.4 ± 4.3	27.0 ± 4.2	ns				
Clinical grade										
Symptom duration (years)	3.2 ± 2.6	3.4 ± 3.1	2.8 ± 2.0	3.2 ± 2.4	3.3 ± 2.8	ns				
Pre-shunt NPH-score ^a	11 (6–14)	11 (9–12)	11 (6–14)	11 (9–13)	12 (8–14)	^b P<0.05				
Gait sub-score	3 (2-4)	4 (3–4)	3 (2-4)	3 (2-4)	4 (3–4)	ns				
Incontinence sub-score	4 (1–5)	4 (3–4)	4 (1–5)	4 (3–5)	4 (2–5)	°P<0.05				
Dementia sub-score	4 (2–5)	4 (3–4)	4 (2–5)	4 (3–5)	4 (3–5)	ns				
Tests of cognitive function										
Mini-mental state (MMS)	27 (14–30)	26 (16–30)	28 (17–30)	27 (20-30)	27 (14–30)	ns				

Categorical data presented as numbers; continuous data presented as mean ± standard deviation, NPH-scores and MMS presented as median (ranges in parentheses). Significant differences between dosage groups were determined by the Pearson Chi-square test for categorical data and by ANOVA with Bonferroni post-hoc tests for continuous data. ^aNPH-score refers to our previously published grading of NPH symptoms (5). ^b0 mmol/1.5T MRI and 0.25 mmol/1.5T MRI vs. 0.50 mmol/3T MRI. ^c0.10 mmol and 0.25 mmol vs. 3T MRI.50 mmol. Ns, Non-significant.

hippocampus, amygdala, caudate, putamen, and ventricles) (34, 35). The MR images of each patient were used to create a median template registered to the baseline (36), and for each patient, the MR images were registered to the corresponding template applying a rigid transformation (36). The registrations were checked manually to correct any registration errors. Adjustments for changes in the gray-scale between MRI scans were made by dividing the T1 signal unit for each time point by the T1 signal unit of a reference region of interest (ROI) for the respective time point placed within the posterior part of the orbit (37). This normalized T1 signal unit corrects for baseline changes of image greyscale due to automatic image scaling. For visualization, a median template image of each patient group was created for each time point, and a relative change in intensity from before intrathecal gadobutrol to 24 h after gadobutrol was computed. The image was constructed by using the median value of each segmented region, and subsequent using the median of the cohort.

Criteria for Assessing the Lowest Acceptable Dose of Intrathecal Gadobutrol

The criteria for the lowest possible dose of intrathecal gadobutrol refer to the lowest dose needed to maintain necessary diagnostic information: (1) Tracer enrichment in CSF at vertex was obligatory since tracer enrichment in CSF is a requirement for glymphatic enhancement. We previously reported a significant correlation between enrichment in CSF and nearby brain parenchyma (24, 26), and between CSF and nearby parasagittal dura (38). (2) Ventricular tracer enrichment allowing for reliable assessment of ventricular reflux grade. (3) Tracer enrichment

in parenchyma allowing for reliable assessment of glymphatic enhancement in brain parenchyma.

MRI Biomarkers of CSF Space Morphology and Neuro-Degeneration

Following our standardized protocol, three MRI biomarkers of CSF space morphology were determined: (a) Evans' index was determined from T1-weighted axially reconstructed images in a plane parallel to a plane defined by a line between the anterior and posterior commissures (AC-PC plane), respectively (1 mm thickness), which is the dividend between the largest diameter of the frontal horns and the largest inner diameter of the cranium in the same slice (39). (b) The callosal angle was measured on T1-weighted coronal images perpendicular to the AC-PC plane, representing the angle between lateral ventricles at the level of the posterior commissure (40). (c) The DESH (disproportional enlarged subarachnoid space hydrocephalus) sign (41) was assessed on T1-weighted coronal images and scored as yes/no; the DESH sign is the combination of 1. Enlarged ventricles; 2. Widening of Sylvian fissure; 3. Tight sulci at upper/medial cerebral convexities.

Our routine further included the determination of three MRI biomarkers of neurodegeneration: (a) The Schelten's score (42) for medial temporal atrophy (MTA) is a visual rating of the width of the choroid fissure, the width of the temporal horn, and the height of the hippocampal formation [Score 0 (no atrophy), score 1 (only widening of choroid fissure), score 2 (also widening of the temporal horn of lateral ventricle), score 3 (moderate loss of hippocampal volume, decrease in height), and score 4 (severe volume loss of hippocampus)]. (b) The Fazeka's scale for white

TABLE 2 | MRI biomarkers of CSF dynamics, ventriculomegaly and neurodegeneration for the different treatment groups.

	Total material		Intrathecal	gadobutrol dos			
				1.5T MRI		3T MRI	Significance
			0.10 mmol	0.25 mmol	0.50 mmol	0.50 mmol	
CSF dynamics							
Ventricular reflux	Grade 0	3 (3%)	2 (13%)	-	1 (6%)	-	$^{a}P = 0.01$
	Grade 1	2 (2%)	-	-	-	2 (6%)	
	Grade 2	1 (1%)	-	-	-	1 (3%)	
	Grade 3	46 (52%)	12 (80%)	13 (54%)	11 (65%)	10 (30%)	
	Grade 4	37 (42%)	1 (7%)	11 (46%)	5 (29%)	20 (61%)	
CSF space anatomy							
Evans index		0.38 ± 0.04	0.37 ± 0.03	0.38 ± 0.05	0.38 ± 0.03	0.38 ± 0.04	ns
Callosal angel		68.6 ± 20.1	63.2 ± 15.8	67.7 ± 18.2	68.1 ± 18.1	72.0 ± 24.2	ns
DESH (Present/Absent; %)		57/92 (62%)	10/15 (67%)	16/25 (64%)	14/19 (74%)	17/33 (52%)	ns
Neurodegeneration biomarkers							
Scheltens MTA	Grade 0	-	-	-	-	-	ns
	Grade 1	5 (5%)	1 (7%)	1 (4%)	1 (5%)	2 (6%)	
	Grade 2	58 (63%)	7 (47%)	14 (56%)	12 (63%)	25 (76%)	
	Grade 3	29 (32%)	7 (47%)	10 (40%)	6 (32%)	6 (18%)	
Fazekas scale	Grade 0	7 (7.6%)	-	1 (4%)	3 (16%)	3 (9%)	ns
	Grade 1	32 (34.8%)	4 (27%)	10 (40%)	8 (42%)	10 (30%)	
	Grade 2	33 (35.9%)	7 (47%)	10 (40%)	5 (26%)	11 (33%)	
	Grade 3	20 (21.7%)	4 (27%)	4 (16%)	3 (16%)	9 (27%)	
Entorhinal Cortex Thickness (mm)		2.1 ± 0.3	2.1 ± 0.3	2.2 ± 0.2	2.3 ± 0.3	2.0 ± 0.4	^b P<0.001 ^c P = 0.0

CSF, Cerebrospinal fluid; DESH, Disproportional enlarged subarachnoid space hydrocephalus; ERC, entorhinal cortex; MRI, magnetic resonance imaging; MTA, medial temporal atrophy. Significant differences between groups were determined by Pearson Chi-square test for categorical data and by ANOVA with Bonferroni post hoc tests for continuous data: ^a0.1 mmol/1.5T MRI vs.0.25 mmol/1.5T MRI vs.0.25 mmol/1.5T MRI vs.0.25 mmol/1.5T MRI vs.0.50 mmol/1.5T MRI vs.0.50 mmol/1.5T MRI.

matter lesions (43) includes four scores and was assessed at FLAIR [Score 0: None or a single punctate white matter hyperintensity lesion. Score 1: Multiple punctate lesions. Score 2: The beginning confluence of lesions (bridging). Score 3: Large confluent lesions]. (c) Entorhinal cortex thickness was determined on coronally reconstructed T1 volume acquisitions with 1 mm slice thickness at the level of the hippocampal sulcus and measured from the entorhinal cortex surface to the gray/white matter interface, and midway between the tentative location of parasubiculum and perirhinal cortex, as previously described (26).

Statistical Analyses

Statistical analyses were performed using SPSS version 27 (IBM Corporation, Armonk, NY, USA) and Stata/SE 16.1 (StataCrop LLC, College Station, TX, USA).

Continuous data were presented as mean (SD) or mean (95% CI), as appropriate. Group difference between categorical or continuous data was assessed with Pearson Chi-square test or independent samples *t*-test, respectively. Repeated measurements were examined with linear mixed models by maximum likelihood estimation using a subject-specific random intercept. Using the estimated marginal mean from the statistical model, we tested the difference between the individuals with different intrathecal doses and 1.5T or 3T MRI at each time point. The normal distribution assumptions were assessed with

descriptive statistics, boxplots, and histograms. It was also conducted for other data in both groups.

Statistical significance was accepted at the 0.05 level (two-tailed).

RESULTS

Patient Material

The study was performed from October 2015 to October 2021 and included 95 patients with iNPH who fulfilled the diagnostic criteria of "Probable" iNPH (or "Possible" iNPH if ICP was not measured in our department), according to the American-European guidelines (2). Demographic and clinical information about the patients is shown in **Table 1**. The patients who received different doses of intrathecal gadobutrol (1.5T MRI: 0.1 mmol, n = 18;0.25 mmol, n = 25; 0.50 mmol, n = 19. 3T MRI: 0.50 mmol, n = 33) were comparable, except for significant differences in iNPH scores between some groups (**Table 1**).

The MRI biomarkers of ventriculomegaly and neurodegeneration were comparable across the dosage groups (**Table 2**). Notably, the estimation of entorhinal cortex thickness differed between the groups examined in the 1.5T vs. 3T MRI scanners (**Table 2**), probably related to the higher signal-to-noise ratio in the 3T vs. the 1.5T MRI and thereby better distinction of the gray-/white matter interface.

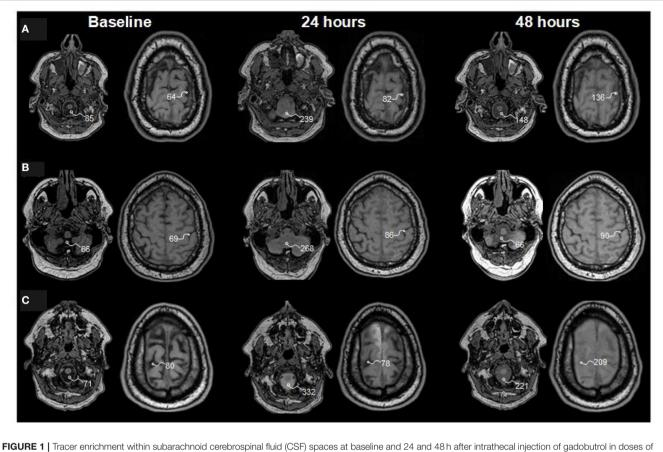

(A) 0.10 mmol, (B) 0.25 mmol, and (C) 0.50 mmol. Reconstructed axial T1 weighted images from three patients with idiopathic normal pressure hydrocephalus (iNPH) who were examined in a 1.5T MRI scanner. The T1 signal unit values within regions of interest in cisterna magna and at the vertex are shown and exemplify the strongest increase of T1 signal units after intrathecal gadobutrol in the dose of 0.5 mmol. For analysis of change in T1 signal units, we further normalize the T1 signal units against a region of interest placed within the posterior part of the orbit (not shown here), which provides normalized signal units (37). See **Tables 3**, **4**.

In this cohort of 95 patients with iNPH, it should be noted that ventricular reflux grade 3–4 was present in 83/89 (93%) of patients, an MTA score of 3 was seen in 29/92 (32%) of patients, and a Fazekas score of 3 in 20/92 (22%) of patients.

Tracer Enrichment Within the Subarachnoid CSF Space

Intrathecal gadobutrol enriched the CSF of the subarachnoid space, which is visualized as the increase in the T1 signal units. **Figure 1** shows in three patients with iNPH the changes in T1 signal units before normalization within CSF regions of interest at cisterna magna and vertex after different doses of intrathecal gadobutrol. The dose-dependent enrichment of CSF spaces is further presented in **Figure 2** as the percentage change in normalized T1 signal at 24 and 48 h within CSF of cisterna magna (**Figure 2A**), vertex (**Figure 2B**), and velum interpositum (**Figure 2C**). **Table 3** further presents for the different regions the signal units, as well as signal unit ratio and percentage change after 24 and 48 h from before contrast. The tracer enrichment in CSF at vertex after intrathecal gadobutrol in a dose of 0.10 mmol was deemed too low (**Figure 2C**). There were significant differences for the different doses of intrathecal gadobutrol (0.10,

0.25, or 0.50 mmol), and marked differences in tracer enrichment within CSF between 1.5T and 3T MRI scanners for the same dose of intrathecal gadobutrol (0.50 mmol) (**Figures 2D–F**).

Ventricular Reflux of Tracer

The grading of ventricular reflux of CSF tracer differed somewhat between groups receiving either 0.10 or 0.25 mmol (Table 2). How differences in ventricular reflux at 24 h are visualized for different doses of intrathecal gadobutrol are illustrated in Figure 3. The percentage increase in normalized T1 signal within ventricles at 24 h at the group level is shown in Figure 4; information about signal units and signal unit ratios are presented in Table 3. As further demonstrated in Figures 5A-C, there was a dose-dependent change in normalized T1 signal within ventricles at 24 h. Notably, all three doses of 0.10, 0.25, and 0.5 mmol were adequate for the visualization of ventricular reflux grade at 24 h (Figures 5A-C). The ventricular tracer enrichment differed markedly between the 1.5T and 3T MRI scanners (Figures 5D-F). Hence, the visualization of ventricular reflux assessment is affected by both dose and magnetic field strength, but the information about reflux grade is maintained by an intrathecal dose of 0.10 mmol gadobutrol.

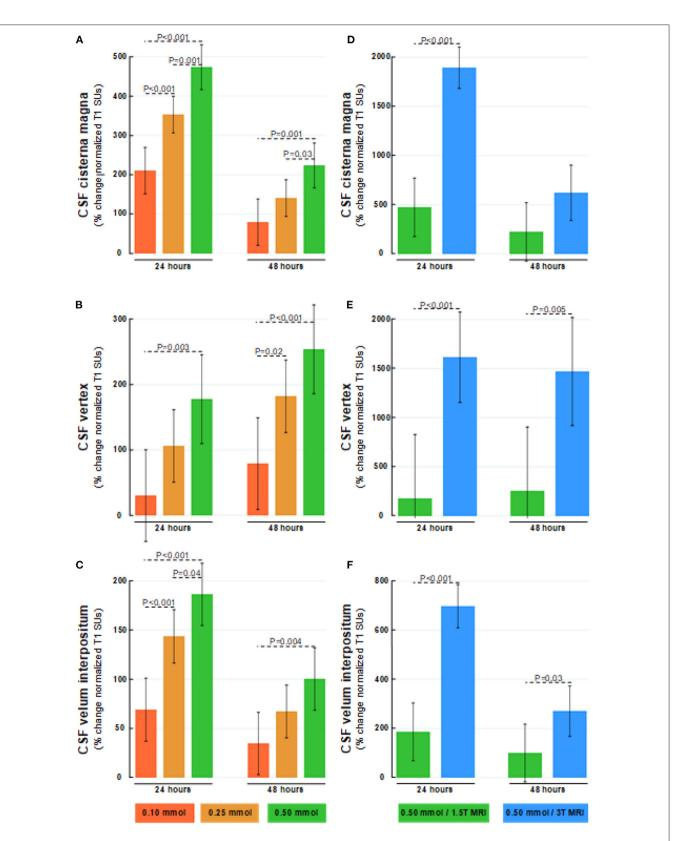

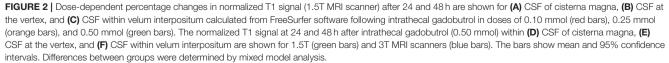

TABLE 3 | Dose-dependent change in T1 signal units and normalized T1 signal within some regions of interest.

	0.10 mmol/1.5T MRI											
	Pre			24 h				48 h				
Anatomical region	ROI	REF	SU-ratio	ROI	REF	SU-ratio	%Change	ROI	REF	SU-ratio	%Change	
CSF cisterna magna	85 ± 17	386 ± 59	0.22 ± 0.04	253 ± 54	385 ± 56	0.67 ± 0.15	210 ± 89	156 ± 44	397 ± 61	0.39 ± 0.08	79 ± 41	
CSF vertex	80 ± 19	386 ± 59	0.21 ± 0.04	101 ± 43	385 ± 56	0.26 ± 0.09	30 ± 50	144 ± 43	397 ± 61	0.36 ± 0.10	79 ± 47	
CSF velum interpositum	128 ± 26	386 ± 59	0.33 ± 0.05	215 ± 50	385 ± 56	0.56 ± 0.12	70 ± 35	174 ± 32	397 ± 61	0.44 ± 0.08	35 ± 20	
4th ventricle	100 ± 13	386 ± 59	0.26 ± 0.04	222 ± 46	385 ± 56	0.58 ± 0.11	125 ± 36	160 ± 34	397 ± 61	0.40 ± 0.07	57 ± 30	
3rd ventricle	93 ± 11	386 ± 59	0.24 ± 0.02	206 ± 54	385 ± 56	0.54 ± 0.13	123 ± 123	150 ± 36	397 ± 61	0.38 ± 0.08	57 ± 33	
Lateral ventricles	93 ± 11	386 ± 59	0.24 ± 0.02	182 ± 53	385 ± 56	0.47 ± 0.12	98 ± 50	140 ± 33	397 ± 61	0.35 ± 0.07	48 ± 32	
Cerebral cortex	221 ± 27	386 ± 59	0.58 ± 0.05	240 ± 31	385 ± 56	0.63 ± 0.05	9 ± 7	241 ± 32	397 ± 61	0.61 ± 0.05	6 ± 4	
Cerebral white matter	282 ± 35	386 ± 59	0.73 ± 0.05	289 ± 34	385 ± 56	0.76 ± 0.05	4 ± 4	297 ± 39	397 ± 61	0.75 ± 0.06	3 ± 3	
						0.25 mmol/1	.5T MRI					
CSF cisterna magna	80 ± 12	365 ± 44	0.22 ± 0.03	368 ± 77	382 ± 49	0.98 ± 0.22	353 ± 115	200 ± 44	389 ± 56	0.52 ± 0.12	141 ± 56	
CSF vertex	69 ± 16	365 ± 44	0.19 ± 0.04	136 ± 80	382 ± 49	0.37 ± 0.24	106 ± 158	195 ± 63	389 ± 56	0.52 ± 0.20	182 ± 123	
CSF velum interpositum	120 ± 18	365 ± 44	0.33 ± 0.05	304 ± 57	382 ± 49	0.81 ± 0.18	145 ± 53	211 ± 36	389 ± 56	0.55 ± 0.11	67 ± 32	
4th ventricle	94 ± 14	365 ± 44	0.26 ± 0.03	334 ± 69	382 ± 49	0.89 ± 0.21	244 ± 76	202 ± 41	389 ± 56	0.53 ± 0.11	105 ± 42	
3rd ventricle	87 ± 9	365 ± 44	0.24 ± 0.02	320 ± 73	382 ± 49	0.85 ± 0.22	252 ± 84	192 ± 42	389 ± 56	0.50 ± 0.12	108 ± 45	
Lateral ventricles	86 ± 8	365 ± 44	0.24 ± 0.02	274 ± 61	382 ± 49	0.72 ± 0.17	210 ± 66	177 ± 39	389 ± 56	0.46 ± 0.10	96 ± 42	
Cerebral cortex	200 ± 30	365 ± 44	0.55 ± 0.07	253 ± 29	382 ± 49	0.67 ± 0.08	23 ± 19	246 ± 28	389 ± 56	0.64 ± 0.07	17 ± 15	
Cerebral white matter	260 ± 29	365 ± 44	0.71 ± 0.05	295 ± 28	382 ± 49	0.78 ± 0.06	9 ± 5	297 ± 32	389 ± 56	0.77 ± 0.06	8 ± 5	
						0.50 mmol/1	.5T MRI					
CSF cisterna magna	82 ± 16	382 ± 42	0.22 ± 0.03	475 ± 183	389 ± 42	1.21 ± 0.44	473 ± 222	276 ± 101	403 ± 43	0.69 ± 0.26	224 ± 127	
CSF vertex	68 ± 11	382 ± 42	0.18 ± 0.03	188 ± 165	389 ± 42	0.47 ± 0.39	178 ± 223	250 ± 119	403 ± 43	0.62 ± 0.29	254 ± 159	
CSF velum interpositum	121 ± 21	382 ± 42	0.32 ± 0.04	345 ± 139	389 ± 42	0.90 ± 0.38	186 ± 143	250 ± 82	403 ± 43	0.63 ± 0.22	100 ± 79	
4th ventricle	102 ± 15	382 ± 42	0.27 ± 0.04	375 ± 160	389 ± 42	0.97 ± 0.42	269 ± 174	249 ± 88	403 ± 43	0.63 ± 0.23	136 ± 91	
3rd ventricle	91 ± 8	382 ± 42	0.24 ± 0.01	359 ± 162	389 ± 42	0.93 ± 0.44	290 ± 191	235 ± 91	403 ± 43	0.59 ± 0.24	148 ± 105	
Lateral ventricles	92 ± 14	382 ± 42	0.24 ± 0.03	313 ± 140	389 ± 42	0.81 ± 0.38	247 ± 175	214 ± 80	403 ± 43	0.54 ± 0.21	128 ± 96	
Cerebral cortex	214 ± 28	382 ± 42	0.56 ± 0.05	265 ± 40	389 ± 42	0.68 ± 0.09	23 ± 24	272 ± 33	403 ± 43	0.68 ± 0.07	22 ± 19	
Cerebral white matter	276 ± 30	382 ± 42	0.72 ± 0.05	301 ± 28	389 ± 42	0.78 ± 0.06	7 ± 8	319 ± 30	403 ± 43	0.79 ± 0.05	10 ± 8	
						0.50 mmol/	3T MRI					
CSF cisterna magna	14 ± 6	187 ± 89	0.07 ± 0.02	254 ± 125	185 ± 90	1.41 ± 0.48	1893 ± 844	131 ± 73	241 ± 130	0.59 ± 0.32	810 ± 584	
CSF vertex	10 ± 5	187 ± 89	0.05 ± 0.02	146 ± 139	185 ± 90	0.79 ± 0.67	1616 ± 1741	165 ± 154	241 ± 130	0.70 ± 0.55	1295 ± 1157	
CSF velum interpositum	32 ± 18	187 ± 89	0.17 ± 0.03	235 ± 127	185 ± 90	1.29 ± 0.43	698 ± 338	154 ± 78	241 ± 130	0.69 ± 0.26	328 ± 197	
4th ventricle	18 ± 10	187 ± 89	0.10 ± 0.02	224 ± 117	185 ± 90	1.24 ± 0.46	1242 ± 583	114 ± 48	241 ± 130	0.53 ± 0.26	510 ± 333	
3rd ventricle	20 ± 11	187 ± 89	0.10 ± 0.01	225 ± 122	185 ± 90	1.25 ± 0.48	1137 ± 528	117 ± 53	241 ± 130	0.55 ± 0.28	460 ± 313	
Lateral ventricles	14 ± 8	187 ± 89	0.07 ± 0.02	168 ± 95	185 ± 90	0.94 ± 0.44	1534 ± 818	79 ± 41	241 ± 130	0.39 ± 0.25	556 ± 474	
Cerebral cortex	59 ± 32	187 ± 89	0.31 ± 0.02	105 ± 52	185 ± 90	0.57 ± 0.12	86 ± 40	124 ± 67	241 ± 130	0.52 ± 0.12	67 ± 38	
Cerebral white matter	106 ± 51	187 ± 89	0.56 ± 0.04	134 ± 64	185 ± 90	0.73 ± 0.08	30 ± 14	177 ± 92	241 ± 130	0.74 ± 0.11	30 ± 16	

ROI, Region of interest for each anatomical region. REF, Reference region of interest within the posterior orbit. SU-Ratio, Signal unit ratio refers to signal unit within the particular region of interest (ROI) divided by the unit within the orbita serving as reference (REF). The percentage (%) change refers to the percentage change in signal unit ratio after 24 and 48 h relative to before contrast (Pre).

There was a close association between ventricular reflux grade and tracer enrichment within ventricles for intrathecal gadobutrol in doses of 0.10 or 0.50 mmol (**Figure 6**).

Furthermore, it should be noted that more pronounced ventricular reflux was accompanied by reduced callosal angle (ventricular reflux scores 0–2 vs. 3–4: 95 \pm 40° vs. 67 \pm 17°; *P* = 0.001; independent samples *t*-test).

Tracer Enrichment Within the Brain Parenchyma

As illustrated in **Figure 7**, the CSF tracer enrichment within the brain parenchyma, indicative of glymphatic enhancement, depended on the dose of intrathecal gadobutrol, as well as on the application of either 1.5T or 3T MRI. Intrathecal gadobutrol in a dose 0.10 mmol gave significantly less change in normalized

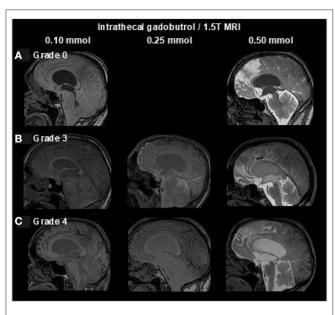

FIGURE 3 | Dose-dependent visualization of ventricular reflux of CSF tracer from sagittal reconstructed T1 weighted images (1.5T MRI) at 24 h after intrathecal gadobutrol in doses of 0.10, 0.25, and 0.50 mmol. Ventricular reflux is categorized into five categories: (A) Grade 0: No supra-aqueductal reflux. Grade 1: Sign of supra-aqueductal reflux Day 1. Grade 2: Transient enrichment of lateral ventricles Day 1. (B) Grade 3: Lasting enrichment of lateral ventricles Day 2 (not isointense with CSF subarachnoid). (C) Grade 4: Lasting enrichment of lateral ventricles Day 2 (isointense with CSF subarachnoid). At 1.5T, MRI was not obtained post-contrast at Day 1, which allowed for scoring of grades 0, 3, and 4 only. In iNPH, we only consider grades 3 to 4 Day 2 at 24 h as abnormal (18).

T1 signal within the cerebral cortex (**Figure 8A**) and cerebral white matter (**Figure 8B**). See also **Table 3**. An intrathecal dose of 0.10 mmol gadobutrol gave an average increase in normalized T1 signals below 10% in the cerebral cortex (**Figure 8A**) and below 5% in subcortical white matter (**Figure 8B**), which we deemed insufficient for assessment of glymphatic enhancement. After intrathecal gadobutrol in a dose of 0.50 mmol, the 1.5T MRI scanner gave markedly lower tracer enrichment in the cerebral cortex (**Figure 8C**) and cerebral white matter (**Figure 8D**) than the 3T MRI scanner. The same results were seen within various brain sub-regions, as further detailed in **Table 4**.

As shown in **Table 5**, there was a highly significant positive correlation between tracer enrichment within the CSF of subarachnoid spaces and tracer enrichment within the brain parenchyma, though correlations were strongest for intrathecal gadobutrol in a dose of 0.5 mmol. Furthermore, the location of measurements matters, with the strongest correlations between CSF tracer at vertex and enrichment in the cerebral cortex and the strongest correlations between CSF tracer at cisterna magna and enrichment within the entorhinal cortex.

Considering the entire material, we also note a significant relationship between entorhinal cortex (ERC) thickness and tracer enrichment within entorhinal cortex gray matter (Figure 9A) and entorhinal cortex white matter (Figure 9B).

Thereby, reduced clearance of tracer from entorhinal cortex shown as higher tracer levels at 24 h was accompanied by the reduced thickness of the entorhinal cortex.

DISCUSSION

This study provides new insights about the utility of intrathecal gadobutrol to assess MRI biomarkers of CSF dynamics and glymphatic enhancement, where a reduction of dose from 0.50 to 0.25 mmol maintained necessary diagnostic information. We deemed a dose of 0.10 mmol insufficient because of too low tracer enrichment in CSF at the vertex and too low enrichment in the cerebral cortex and subcortical white matter. In iNPH, we found significant reflux of tracer toward ventricles (grades 3–4, indicative of marked ventricular re-direction of CSF flow), and a strong association between clearance of tracer from CSF and brain parenchyma, suggesting brain molecular clearance is dependent on CSF clearance. The modest tracer enrichment beneath the skull vertex indicates a minor role of arachnoid granulations in CSF efflux.

In previous studies, we have applied intrathecal gadobutrol in a dose of 0.5 mmol, which has been found safe (30, 31). A systematic review concluded that no severe complications have been shown for gadolinium-based contrast agents in doses of 1.0 mmol and lower, though toxic effects have been shown in doses above 1.0 mmol (28). The present study provides evidence that the diagnostic imaging information of intrathecal gadobutrol is maintained at 0.25 mmol, while a dose of 0.10 mmol seems too low at 1.5T. Moreover, 3T MRI seems preferable above 1.5T MRI, while the latter is sufficient for the biomarkers in question with a dose of 0.25 mmol. Intrathecal MRI contrast agents are presently used off-label, primarily because of potential neurotoxicity and concerns about deposition within the brain (44). However, the risk of deposition within the brain of gadobutrol when given in intrathecal doses of 0.25 or 0.50 mmol seems minor 0. After 4 weeks, we have not found changes in normalized T1 signals in any brain regions (27). After routinely intravenous administration, there is also the passage of contrast to the CSF in humans (45-47) as previously shown in animals (48). Gadobutrol is approved for intravenous use in dosage of 0.1-0.3 mmol/kg, which in a 80 kg adult represents 8-24 mmol body dose, i.e., 16-60 times higher than intrathecal doses of 0.25 and 0.50 mmol, respectively. Therefore, we consider that intrathecal gadobutrol in doses 0.25-0.50 mmol has an acceptable risk profile while the benefit is substantial, given the opportunity to retrieve unique information about disturbed CSF homeostasis. In our opinion, the therapeutic index (i.e., riskbenefit ratio) of intrathecal gadobutrol is acceptable, justifying its clinical application.

In this study, the increasing dose from 0.25 to 0.50 mmol at 1.5T provided only a modest signal increase in CSF spaces and brain tissue (**Figures 2**, **5**, **8**). At this magnetic field strength, it, therefore, seems reasonable to avoid doses higher than 0.25 mmol, while 0.10 mmol was deemed insufficient. It, therefore, seems that an intrathecal dose of 0.25 mmol is close to ideal for 1.5T. The effect on percentage signal increase in CSF and

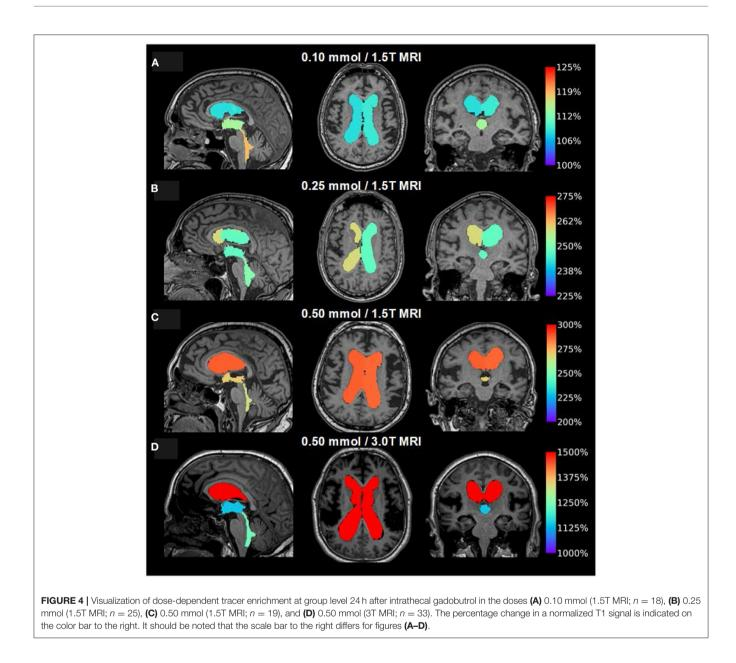

brain tissue by increasing the magnetic field strength was, on the other side, much larger than the effect of increasing the contrast dose. We can therefore not rule out that 0.10 mmol may be sufficient at field strengths higher than 1.5T, and this could be explored in later studies. While the intrinsic signal-tonoise ratio (SNR) in MRI increases with field strength, signal unit change will also depend on the applied TR and TE, and the impact on using 3T at 0.1 mmol will therefore also depend on sequence parameters (49). It should also be noted that T1 signal increase in the MRIs is not necessarily proportional with the concentration of contrast agent, therefore the percentage change in normalized signal units is in this study used with the intention to illustrate by numbers how effects appear visually to a reader of MR images. To further increase sensitivity for the detection of contrast agents within the CSF spaces, other sequences might in future studies show to be of benefit, for instance, postcontrast FLAIR or T1 with blood suppression ("black blood"). Whether these techniques can maintain sufficient sensitivity for detection of enhancement within the brain remains to be seen.

We have previously shown that ventricular reflux of tracer characterizes iNPH disease (18). This study extends our previous observations showing ventricular reflux grades 3–4 in about 9/10 patients with iNPH. Estimation of tracer enrichment within ventricles using FreeSurfer software showed that tracer enrichment closely follows the categorical grading of reflux. Phase-contrast MRI supports the net retrograde aqueductal flow of CSF in iNPH (17, 50, 51). Others also reported

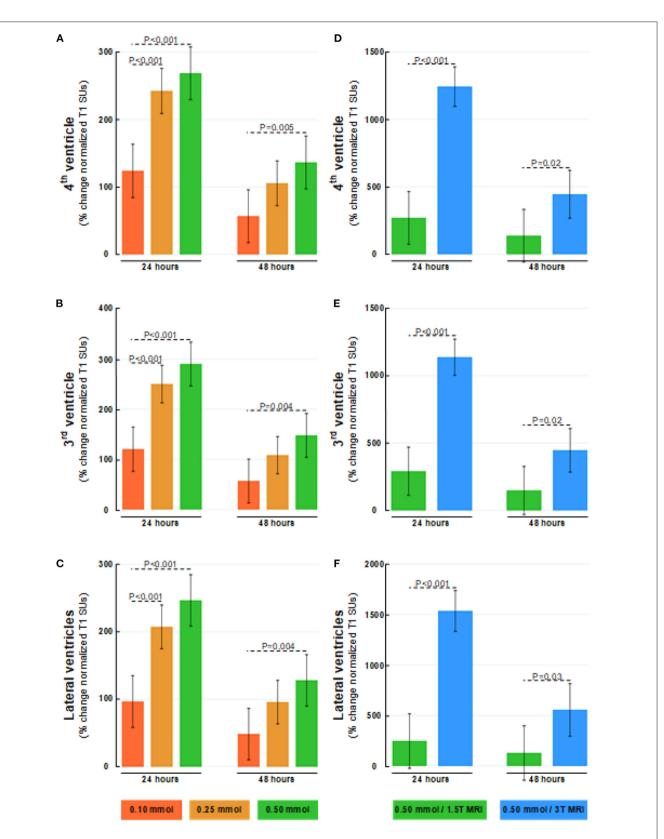

FIGURE 5 | Dose-dependent percentage changes in normalized T1 signal (1.5T MRI scanner) after 24 and 48 h are shown for (A) 4th ventricle, (B) 3rd ventricle, and (C) lateral ventricles following intrathecal gadobutrol in doses of 0.10 (red bars), 0.25 (orange bars), and 0.50 mmol (green bars). The percentage change in normalized T1 signal at 24 and 48 hours after intrathecal gadobutrol (0.50 mmol) within (D) 4th ventricle, (E) 3rd ventricle, and (F) lateral ventricles are shown for 1.5T (green bars) and 3T MRI scanners (blue bars). The bars show mean and 95% CIs. Differences between groups were determined by mixed model analysis.

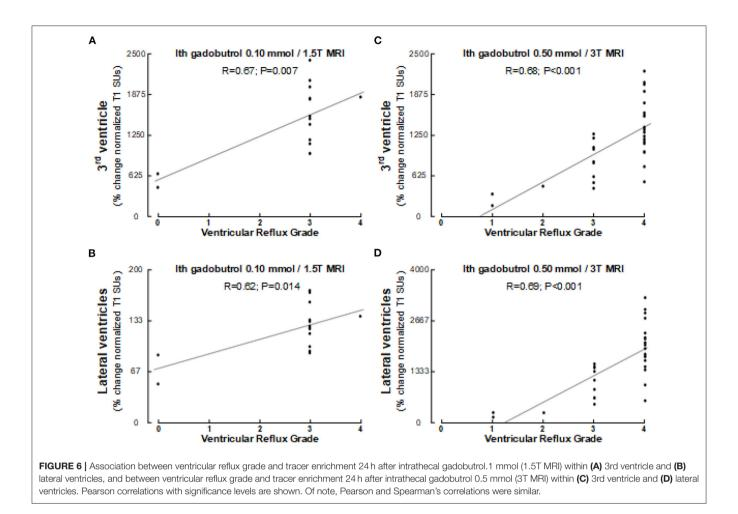

net retrograde CSF flow within the cerebral aqueduct in patients with communicating hydrocephalus (50, 52-56). On the contrary, other disease categories of CSF disturbance, e.g., idiopathic intracranial hypertension and spontaneous intracranial hypotension or brain cysts, demonstrated no ventricular reflux of tracer (17). Likewise, individuals without CSF disturbance showed no ventricular tracer reflux (17), or net retrograde aqueductal flow (51). The ventricular reflux grades 3-4 indicates net CSF flow from fourth to third to lateral ventricles, indicating redirection of CSF flow in iNPH disease. Accordingly, a pressure gradient toward the ventricles enables molecular passage via the cerebral aqueduct into the lateral ventricles and transependymal fluid transport to periventricular white matter. Efflux of CSF also seems to occur via the choroid plexus (57). It is of note that reflux grades 3-4 were accompanied by reduced callosal angle as compared with reflux grades 0-2. Hence, in iNPH, the inward pressure gradient, molecular reflux, and need for transependymal transport may underlie the particular ventricular shape characterized by reduced callosal angle and upward movement of the brain along the zaxis (58).

Whether reflux grade is predictive for shunt responsiveness was out of scope for this work. We have previously shown that patients with iNPH with reflux grades 3–4 also presented with increased pulsatile ICP during overnight ICP monitoring (18), which is highly predictive for shunt responsiveness in iNPH (5). This patient material only included patients with iNPH. With regard to ventricular reflux, only 6 individuals had reflux grades 0–2, in part since grades 1–2 could not be scored at exams performed at 1.5T due to the imaging routine. However, further studies are needed to address this.

Tracer enrichment at vertex peaked after 48 h for all doses, while enrichment in cerebral ventricles peaked at 24 h. In a previous study (59), we found that the time to peak concentration in blood of intrathecal gadobutrol (0.5 mmol) was 12.1 ± 3.8 h. Molecular egress from CSF to blood is therefore much faster than peak CSF concentration at a vertex. While the traditional view states that arachnoid granulations serve as a major route for CSF efflux (60), the present observations point to a minor role of this efflux route.

The brain-wide enrichment of tracer occurs in the extravascular space since the tracer is contained outside the blood

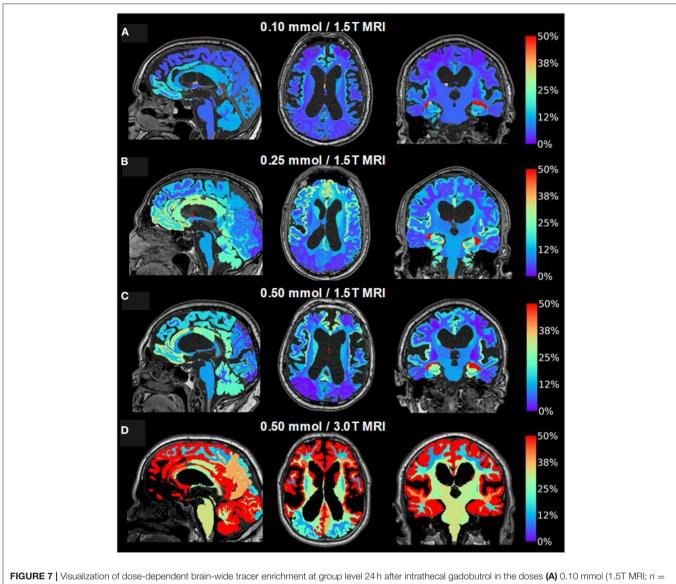

18), (B) 0.25 mmol (1.5T MRI; n = 25), (C) 0.50 mmol (1.5T MRI; n = 19), and (D) 0.50 mmol (3T MRI; n = 33). The percentage change in the normalized T1 signal is indicated on the color bar to the right.

vessels because of the blood-brain barrier. We refer to this as glymphatic enhancement since the tracer passes in the perivascular spaces and the interstitial tissue. Tracer enrichment is most pronounced in brain areas nearby large blood vessels, which may indicate a role of the forces created by the pulsatile arteries. The present observations indicate comparable tracer enrichment within brain parenchyma at 24 h for intrathecal gadobutrol in doses of 0.25 and 0.50 mmol, though tracer was far better visualized by 3T than 1.5T MRI, i.e., the effect of increasing magnetic field strength was larger on contrast dependent T1 signal increase.

It is reasonable to hypothesize that the transport of gadobutrol within the CSF and brain compartments mimics the transport of other molecules and metabolic by-products such as amyloid- β and tau. Intrathecal gadobutrol with a molecular weight of

about 604 Da does not cross a healthy BBB and distributes in the brain via extra-vascular spaces (61). This contrast agent is highly hydrophilic with an estimated hydraulic diameter of <2 nm (27), enabling it to pass between the perivascular and interstitial space via astrocytic endfeet gaps of about 20 nm. In comparison, amyloid- β isomers and tau are cleared along extravascular pathways (22, 62); the outer diameter of amyloid- β oligomers is as well <20 nm (63). While there is no known BBB transporter for tau, some common amyloid- β isoforms have significant clearance over the BBB, even though some of the most toxic amyloid- β isoforms are clear *via* the extravascular pathways (64, 65). Therefore, clearance of gadobutrol from the brain may be a suitable surrogate marker for brain clearance of endogenous metabolites such as toxic amyloid- β isoforms and tau.

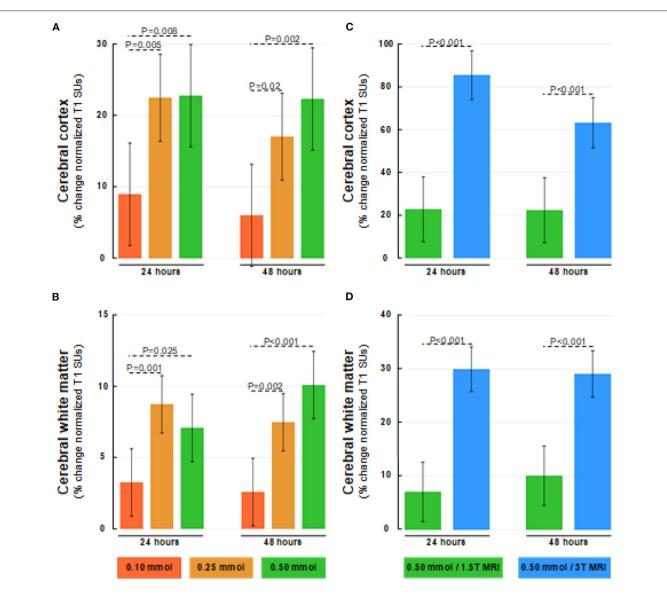

FIGURE 8 | Dose-dependent percentage changes in normalized T1 signal (1.5T MRI scanner) after 24 and 48 h within (A) cerebral cortex (gray matter), and (B) cerebral white matter after intrathecal gadobutrol in doses of 0.10 mmol (red bars), 0.25 mmol (orange bars), and 0.50 mmol (green bars). The percentage change in normalized T1 signal at 24 and 48 h after intrathecal gadobutrol (0.50 mmol) within (C) cerebral cortex (gray matter), and (D) cerebral white matter are shown for 1.5T (green bars) and 3T MRI scanners (blue bars). The bars show mean and 95% CIs. Differences between groups were determined by mixed model analysis.

Since dementia is an important part of iNPH disease, we have particularly addressed the alterations occurring within the entorhinal cortex. This region in the medial temporal lobe provides a major convergent neuronal input to the hippocampus after receiving direct projections from the neocortex. The entorhinal-hippocampal circuit plays a key role in learning and memories for locations and events (66–68). In Alzheimer's disease, neuronal degeneration within the entorhinal cortex occurs at an early time (69). Numerous studies have provided evidence of thinning of the entorhinal cortex visualized by MRI in mild cognitive impairment and dementia such as early Alzheimer's disease (70–74). Moreover, degeneration and thinning of the entorhinal cortex were accompanied

by increased postmortem neurofibrillary tangle burden and amyloid- β (A β) load (75). We previously reported that patients with iNPH presented with reduced entorhinal cortex thickness, as compared with references (18). The present data extend previous observations by demonstrating a significant negative correlation between entorhinal cortex thickness and normalized T1 signal units at 24 h within the entorhinal cortex and entorhinal cortex white matter. Accordingly, higher tracer enrichment at 24 h, which is indicative of reduced molecular clearance, was accompanied by thinning of the entorhinal cortex. This supports the idea that reduced clearance of toxic metabolic by-products may be accompanied by neurodegeneration and hence reduced cortical thickness. The present data highlight that there may be

TABLE 4 | Dose-dependent change T1 signal units and normalized T1 within different brain regions after 24 h.

	0.10 mmol/1.5T MRI											
		Pre		24 h				48 h				
Anatomical region	ROI	REF	Ratio	ROI	REF	Ratio	%Change	ROI	REF	Ratio	%Change	
Frontal cortex (GM)	214 ± 27	386 ± 59	0.56 ± 0.05	233 ± 30	385 ± 56	0.61 ± 0.06	10 ± 8	232 ± 30	397 ± 61	0.59 ± 0.04	6 ± 5	
Frontal cortex (WM)	273 ± 35	386 ± 59	0.71 ± 0.06	280 ± 32	385 ± 56	0.73 ± 0.06	3 ± 4	287 ± 36	397 ± 61	0.73 ± 0.05	2 ± 3	
Temporal cortex (GM)	228 ± 27	386 ± 59	0.59 ± 0.04	251 ± 32	385 ± 56	0.66 ± 0.06	11 ± 7	251 ± 34	397 ± 61	0.63 ± 0.05	7 ± 4	
Temporal cortex (WM)	292 ± 38	386 ± 59	0.76 ± 0.05	303 ± 37	385 ± 56	0.79 ± 0.06	5 ± 4	312 ± 44	397 ± 61	0.79 ± 0.06	4 ± 3	
Parietal cortex (GM)	221 ± 26	386 ± 59	0.58 ± 0.05	237 ± 31	385 ± 56	0.62 ± 0.05	8 ± 7	240 ± 34	397 ± 61	0.61 ± 0.06	6 ± 5	
Parietal cortex (WM)	281 ± 34	386 ± 59	0.73 ± 0.06	287 ± 36	385 ± 56	0.75 ± 0.05	3 ± 4	294 ± 39	397 ± 61	0.75 ± 0.06	2 ± 3	
Occipital cortex (GM)	231 ± 28	386 ± 59	0.60 ± 0.05	251 ± 35	385 ± 56	0.66 ± 0.05	9 ± 7	253 ± 37	397 ± 61	0.64 ± 0.05	7 ± 5	
Occipital cortex (WM)	292 ± 35	386 ± 59	0.76 ± 0.06	302 ± 38	385 ± 56	0.79 ± 0.06	4 ± 5	309 ± 44	397 ± 61	0.78 ± 0.07	3 ± 4	
Cerebellar cortex (GM)	238 ± 28	386 ± 59	0.62 ± 0.05	266 ± 32	385 ± 56	0.70 ± 0.07	13 ± 6	264 ± 38	397 ± 61	0.67 ± 0.06	8 ± 5	
Cerebellar cortex (WM)	293 ± 35	386 ± 59	0.76 ± 0.06	301 ± 34	385 ± 56	0.79 ± 0.07	4 ± 5	310 ± 43	397 ± 61	0.78 ± 0.07	3 ± 4	
Brainstem	281 ± 39	386 ± 59	0.73 ± 0.06	292 ± 40	385 ± 56	0.76 ± 0.08	5 ± 8	299 ± 46	397 ± 61	0.75 ± 0.06	4 ± 6	
Basal ganglia	262 ± 31	386 ± 59	0.68 ± 0.06	273 ± 33	385 ± 56	0.71 ± 0.06	5 ± 4	278 ± 39	397 ± 61	0.70 ± 0.06	3 ± 3	
Limbic structures	255 ± 31	386 ± 59	0.66 ± 0.05	282 ± 36	385 ± 56	0.74 ± 0.06	12 ± 5	277 ± 39	397 ± 61	0.70 ± 0.05	6 ± 3	
					0	.25 mmol/1.5	r Mri					
Frontal cortex (GM)	194 ± 30	365 ± 44	0.53 ± 0.07	251 ± 27	382 ± 49	0.66 ± 0.08	26 ± 21	241 ± 27	389 ± 56	0.63 ± 0.07	19 ± 18	
Frontal cortex (WM)	252 ± 29	365 ± 44	0.69 ± 0.05	287 ± 26	382 ± 49	0.76 ± 0.06	9 ± 5	290 ± 31	389 ± 56	0.75 ± 0.06	8 ± 6	
Temporal cortex (GM)	208 ± 30	365 ± 44	0.57 ± 0.06	266 ± 29	382 ± 49	0.70 ± 0.08	24 ± 18	254 ± 28	389 ± 56	0.66 ± 0.06	16 ± 13	
Temporal cortex (WM)	269 ± 32	365 ± 44	0.74 ± 0.06	309 ± 31	382 ± 49	0.82 ± 0.07	10 ± 6	309 ± 36	389 ± 56	0.80 ± 0.06	8±5	
Parietal cortex (GM)	199 ± 31	365 ± 44	0.55 ± 0.07	243 ± 33	382 ± 49	0.64 ± 0.08	10 ± 0 18 ± 17	243 ± 31	389 ± 56	0.63 ± 0.08	16 ± 17	
Parietal cortex (WM)	259 ± 28	365 ± 44	0.00 ± 0.01 0.71 ± 0.05	289 ± 28	382 ± 49	0.76 ± 0.06	7 ± 5	292 ± 31	389 ± 56	0.76 ± 0.06	6 ± 6	
Occipital cortex (GM)	200 ± 20 210 ± 31	365 ± 44	0.77 ± 0.00 0.58 ± 0.06	260 ± 20 260 ± 33	382 ± 49	0.68 ± 0.08	19 ± 15	252 ± 01 253 ± 30	389 ± 56	0.66 ± 0.06	14 ± 11	
Occipital cortex (WM)	270 ± 31 272 ± 30	365 ± 44	0.30 ± 0.00 0.75 ± 0.05	308 ± 33	382 ± 49	0.00 ± 0.00 0.81 ± 0.06	9 ± 6	305 ± 35	389 ± 56	0.00 ± 0.00 0.79 ± 0.05	8±5	
Cerebellar cortex (GM)	272 ± 30 224 ± 24	365 ± 44	0.73 ± 0.03 0.62 ± 0.05	300 ± 33 291 ± 32	382 ± 49	0.07 ± 0.00 0.77 ± 0.09	3 ± 0 25 ± 11	303 ± 30 271 ± 30	389 ± 56	0.79 ± 0.00 0.70 ± 0.06	14 ± 6	
Cerebellar cortex (WM)	275 ± 30	365 ± 44	0.02 ± 0.03 0.76 ± 0.05	311 ± 31	382 ± 49	0.77 ± 0.03 0.82 ± 0.07	8±6	308 ± 36	389 ± 56	0.70 ± 0.00 0.80 ± 0.06	5 ± 4	
Brainstem		305 ± 44 365 ± 44	0.76 ± 0.05 0.74 ± 0.06		382 ± 49 382 ± 49						5 ± 4 6 ± 4	
	267 ± 31			311 ± 33		0.82 ± 0.08	11 ± 6	300 ± 38	389 ± 56	0.78 ± 0.07		
Basal ganglia	248 ± 27	365 ± 44	0.68 ± 0.04	287 ± 26	382 ± 49	0.76 ± 0.06	12 ± 6	282 ± 32	389 ± 56	0.73 ± 0.05	7 ± 4	
Limbic structures	237 ± 27	365 ± 44	0.65 ± 0.05	303 ± 28	382 ± 49	0.80 ± 0.08	24 ± 11	280 ± 31	389 ± 56	0.72 ± 0.05	12 ± 6	
F 1 1 1 (014)	007 4 00	000 1 40	0.54 + 0.05	000 / 40		.50 mmol/1.51		007 4 05	100 1 10	0.00 + 0.07	04 1 04	
Frontal cortex (GM)	207 ± 26	382 ± 42	0.54 ± 0.05	263 ± 43	389 ± 42	0.68 ± 0.09	26 ± 26	267 ± 35	403 ± 43	0.66 ± 0.07	24 ± 21	
Frontal cortex (WM)	268 ± 29	382 ± 42	0.70 ± 0.05	294 ± 29	389 ± 42	0.76 ± 0.06	8±9	312 ± 32	403 ± 43	0.78 ± 0.05	11 ± 9	
Temporal cortex (GM)	221 ± 27	382 ± 42	0.58 ± 0.05	281 ± 45	389 ± 42	0.72 ± 0.10	26 ± 26	283 ± 33	403 ± 43	0.71 ± 0.07	23 ± 18	
Temporal cortex (WM)	287 ± 32	382 ± 42	0.75 ± 0.05	318 ± 33	389 ± 42	0.82 ± 0.06	9±9	335 ± 32	403 ± 43	0.84 ± 0.06	12 ± 9	
Parietal cortex (GM)	213 ± 30	382 ± 42	0.56 ± 0.06	251 ± 33	389 ± 42	0.65 ± 0.08	17 ± 23	266 ± 32	403 ± 43	0.66 ± 0.07	20 ± 21	
Parietal cortex (WM)	274 ± 30	382 ± 42	0.72 ± 0.05	292 ± 24	389 ± 42	0.75 ± 0.05	4 ± 6	311 ± 29	403 ± 43	0.78 ± 0.05	8 ± 7	
Occipital cortex (GM)	226 ± 32	382 ± 42	0.59 ± 0.06	269 ± 36	389 ± 42	0.69 ± 0.08	17 ± 17	281 ± 33	403 ± 43	0.70 ± 0.07	19 ± 17	
Occipital cortex (WM)	289 ± 32	382 ± 42	0.76 ± 0.06	312 ± 31	389 ± 42	0.81 ± 0.06	6 ± 7	329 ± 28	403 ± 43	0.82 ± 0.06	8 ± 8	
Cerebellar cortex (GM)	236 ± 23	382 ± 42	0.62 ± 0.04	307 ± 52	389 ± 42	0.79 ± 0.12	28 ± 21	300 ± 35	403 ± 43	0.75 ± 0.09	22 ± 16	
Cerebellar cortex (WM)	291 ± 28	382 ± 42	0.76 ± 0.05	318 ± 30	389 ± 42	0.82 ± 0.06	7 ± 8	332 ± 29	403 ± 43	0.83 ± 0.06	9 ± 8	
Brainstem	282 ± 28	382 ± 42	0.74 ± 0.05	320 ± 35	389 ± 42	0.83 ± 0.07	12 ± 10	325 ± 33	403 ± 43	0.81 ± 0.07	9 ± 7	
Basal ganglia	260 ± 23	382 ± 42	0.68 ± 0.04	291 ± 25	389 ± 42	0.75 ± 0.06	11 ± 10	300 ± 25	403 ± 43	0.75 ± 0.05	10 ± 8	
Limbic structures	252 ± 25	382 ± 42	0.66 ± 0.04	320 ± 46	389 ± 42	0.83 ± 0.11	26 ± 19	309 ± 32	403 ± 43	0.77 ± 0.07	17 ± 12	
					(0.50 mmol/3T	MRI					
Frontal cortex (GM)	56 ± 31	187 ± 89	0.29 ± 0.02	104 ± 52	185 ± 90	0.56 ± 0.12	96 ± 44	121 ± 66	241 ± 130	0.51 ± 0.12	74 ± 42	
Frontal cortex (WM)	102 ± 50	187 ± 89	0.54 ± 0.04	129 ± 62	185 ± 90	0.70 ± 0.08	30 ± 14	173 ± 92	241 ± 130	0.73 ± 0.11	32 ± 17	
Temporal cortex (GM)	57 ± 28	187 ± 89	0.30 ± 0.02	109 ± 52	185 ± 90	0.60 ± 0.13	97 ± 41	120 ± 63	241 ± 130	0.51 ± 0.13	71 ± 38	
Temporal cortex (WM)	105 ± 47	187 ± 89	0.56 ± 0.04	142 ± 65	185 ± 90	0.78 ± 0.10	39 ± 17	179 ± 91	241 ± 130	0.76 ± 0.12	35 ± 18	
Parietal cortex (GM)	64 ± 36	187 ± 89	0.34 ± 0.03	102 ± 50	185 ± 90	0.55 ± 0.12	65 ± 38	128 ± 69	241 ± 130	0.54 ± 0.11	60 ± 35	
Parietal cortex (WM)	110 ± 56	187 ± 89	0.59 ± 0.04	133 ± 64	185 ± 90	0.72 ± 0.08	23 ± 13	178 ± 92	241 ± 130	0.75 ± 0.09	25 ± 15	

(Continued)

TABLE 4 | Continued

	0.10 mmol/1.5T MRI											
		Pre			24 h				48 h			
Anatomical region	ROI	REF	Ratio	ROI	REF	Ratio	%Change	ROI	REF	Ratio	%Change	
Occipital cortex (GM)	68 ± 38	187 ± 89	0.35 ± 0.03	108 ± 55	185 ± 90	0.58 ± 0.12	63 ± 35	132 ± 74	241 ± 130	0.55 ± 0.11	53 ± 32	
Occipital cortex (WM)	112 ± 57	187 ± 89	0.59 ± 0.04	140 ± 69	185 ± 90	0.75 ± 0.09	27 ± 15	180 ± 96	241 ± 130	0.75 ± 0.10	23 ± 14	
Cerebellar cortex (GM)	67 ± 32	187 ± 89	0.36 ± 0.03	129 ± 63	185 ± 90	0.71 ± 0.13	98 ± 35	139 ± 70	241 ± 130	0.59 ± 0.11	64 ± 25	
Cerebellar cortex (WM)	113 ± 52	187 ± 89	0.61 ± 0.04	148 ± 74	185 ± 90	0.80 ± 0.08	32 ± 13	182 ± 96	241 ± 130	0.76 ± 0.09	25 ± 10	
Brainstem	118 ± 57	187 ± 89	0.63 ± 0.04	156 ± 76	185 ± 90	0.84 ± 0.07	34 ± 12	188 ± 101	241 ± 130	0.78 ± 0.09	23 ± 11	
Basal ganglia	94 ± 47	187 ± 89	0.50 ± 0.04	126 ± 61	185 ± 90	0.68 ± 0.07	42 ± 18	156 ± 83	241 ± 130	0.65 ± 0.08	29 ± 15	
Limbic structures	86 ± 41	187 ± 89	0.46 ± 0.03	148 ± 69	185 ± 90	0.81 ± 0.12	82 ± 27	158 ± 81	241 ± 130	0.67 ± 0.11	48 ± 23	

ROI, Region of interest for each anatomical region. REF, Reference region of interest within the posterior orbit. SU-Ratio, Signal unit ratio refers to signal unit within the particular region of interest (ROI) divided by the signal unit within the orbita serving as reference (REF). The percentage (%) change refers to the percentage change in signal unit ratio after 24 and 48 h relative to before contrast (Pre).

TABLE 5 | Correlations between tracer enrichment within subarachnoid CSF spaces and brain parenchyma.

	2	4 h after ith gadobutr	ol	48 h after ith gadobutrol					
	CSF cisterna magna	CSF vertex	CSF velum interpositum	CSF cisterna magna	CSF vertex	CSF velum interpositum			
1.5T MRI									
Ith gadobutrol 0.10 mm	ol								
Cerebral cortex (GM)	$R = 0.32; {\rm ns}$	R = 0.65; P = 0.009	$R = 0.06; \rm ns$	R = 0.33; ns	R = 0.53; P = 0.041	R = -0.13; ns			
Cerebral white matter	$R = 0.22; \rm ns$	R = 0.47; ns	$R = 0.10; \rm ns$	$R = 0.30; \rm ns$	$R = 0.50; \rm ns$	R = -0.26; ns			
Entorhinal cortex (GM)	R = 0.54; P = 0.040	R = 0.55; P = 0.034	R = -0.03; ns	R = 0.51; P = 0.054	$R = 0.44; \rm ns$	R = 0.07; ns			
Entorhinal cortex (WM)	$R = 0.44; {\rm ns}$	R = 0.47; ns	R = 0.04; ns	R = 0.62; P = 0.013	$R = 0.39; \rm ns$	R = -0.09; ns			
Ith gadobutrol 0.25 mm	ol								
Cerebral cortex (GM)	$R = 0.38; \rm ns$	$R = 0.28; \rm ns$	R = 0.82; P < 0.001	R = 0.42; P = 0.041	R = 0.55; P = 0.005	$R = 0.24; \rm ns$			
Cerebral white matter	R = 0.43; P = 0.036	R = 0.49; P = 0.015	-	R = 0.27; ns	R = 0.58; P = 0.003	$R = 0.36; \rm ns$			
Entorhinal cortex (GM)	R = 0.61; P = 0.002	$R = 0.08; \rm ns$	$R = 0.30; \rm ns$	R = 0.59; P = 0.002	R = 0.43; P = 0.035	$R = 0.33; \mathrm{ns}$			
Entorhinal cortex (WM)	R = 0.67; P < 0.001	$R = 0.25; \rm ns$	R = 0.43; P = 0.035	R = 0.46; P = 0.025	$R = 0.35; \rm ns$	$R = 0.36; \rm ns$			
Ith gadobutrol 0.50 mm	ol								
Cerebral cortex (GM)	R = 0.60; P = 0.015	R = 0.75; P = 0.001	R = 0.52; P = 0.029	R = 0.73; P = 0.001	R = 0.63; P = 0.009	R = 0.60; P = 0.00			
Cerebral white matter	R = 0.63; P = 0.009	R = 0.58; P = 0.02	<i>R</i> = 0.78; <i>P</i> < 0.001	R = 0.76; P = 0.001	R = 0.50; P = 0.049	R = 0.81; P < 0.00			
Entorhinal cortex (GM)	R = 0.81; P < 0.001	R = 0.59; P = 0.016	R = 0.78; P < 0.001	R = 0.90; P < 0.001	R = 0.54; P = 0.030	R = 0.88; P < 0.00			
Entorhinal cortex (WM)	R = 0.73; P = 0.001	R = 0.55; P = 0.026	R = 0.82; P < 0.001	R = 0.78; P < 0.001	R = 0.47; ns	R = 0.88; P < 0.00			
3T MRI									
Ith gadobutrol 0.50 mm	ol								
Cerebral cortex (GM)	R = 0.53; P = 0.002	R = 0.67; P < 0.001	R = 0.38; P = 0.032	R = 0.80; P = 0.006	R = 0.70; P = 0.023	$R = 0.44; \rm ns$			
Cerebral white matter	R = 0.56; P = 0.001	<i>R</i> = 0.61; <i>P</i> < 0.001	R = 0.40; P = 0.025	R = 0.77; P = 0.009	R = 0.73; P = 0.017	$R = 0.40; \rm ns$			
Entorhinal cortex (GM)	R = 0.74; P < 0.001	R = 0.49; P = 0.005	R = 0.48; P = 0.005	R = 0.88; P = 0.001	R = 0.60; ns	R = 0.57; ns			
Entorhinal cortex (WM)	R = 0.70; P < 0.001	R = 0.50; P = 0.004	R = 0.51; P = 0.003	R = 0.94; P < 0.001	R = 0.69; P = 0.026	R = 0.46; ns			

Pearson correlations were determined from percentage change in tracer enrichment (normalized T1 signal units) after 24 and 48 h as Pearson correlation coefficients with the significance level.

some differences when estimating entorhinal cortex thickness from 1.5T and 3T MRI, this is probably an effect of increased SNR at 3T MRI and thereby better ability to discriminate the cortical boundaries.

One important observation supporting our previous findings (24, 26) is that tracer enrichment within the brain, here

exemplified by the cerebral cortex and entorhinal cortex, is strongly correlated with tracer enrichment in CSF. The correlation was strongest for nearby CSF and parenchymal regions. Since diffusion may be an important mechanism behind molecular transport in the brain (76), the concentration within the CSF may as well be crucial for molecular brain enrichment from CSF. In patients with iNPH, molecular clearance from subarachnoid spaces is impaired (24); the present data further show that clearance of tracer from the subarachnoid CSF spaces was dose-dependent. Concerning glymphatic function, the role of CSF *per se* has received less attention. For a particular molecule, its glymphatic transport probably is affected by the concentration within the subarachnoid CSF spaces. In this regard, it may be proposed that the meningeal lymphatic vessels play a key role in molecular egress from CSF spaces.

The presently described imaging biomarkers provide some information about the pathophysiology behind iNPH, which is further summarized in Figure 10. (1) In iNPH, the flow of CSF is redirected toward the ventricles where transependymal transport of the water and molecular components of CSF may be an essential component. (2) Given the protracted and limited enrichment at a vertex, CSF absorption via arachnoid granulations to the superior sagittal sinus may play a minor role. (3) Delayed clearance from CSF may be instrumental for glymphatic failure. (4) Glymphatic failure affecting the entorhinal cortex may be partaking in the cognitive decline of iNPH patients. (5) In iNPH, defective meningeal lymphatic clearance may be a common cause behind the impaired CSF turnover and glymphatic failure characterizing the disease. Several lines of evidence suggest a crucial role of meningeal lymphatic CSF drainage for removal of cerebral waste products in age-related cognitive decline and Alzheimer's disease (82-84). Experimental data suggest that defective meningeal lymphatic clearance may impair the clearance of neurotoxic metabolites from CSF (85). The meningeal lymphatic drainage capacity becomes impaired with increasing age (83). In humans, the intrathecal MRI contrast agent serving as a CSF tracer passes from subarachnoid CSF to parasagittal dura (38) and to extra-cranial lymph nodes (86).

Some limitations of this study should be noted. At intrathecal enhanced MRI, contrast-induced T1 signal increase is an expression of an increased amount of contrast agent, but necessarily not proportional to changes in concentration. For that, T1 maps would have been necessary, which was beyond the scope of this study. In addition to different magnetic field strengths at 1.5T and 3T, respectively, the T1 gradient echo also differed. Regarding ventricular reflux grading, the imaging routine at 1.5T did not allow for categorizing patients into grades 1 or 2, however, did 9/10 iNPH have grades 3-4 at 1.5T and 3T combined. Furthermore, the study does not incorporate observations from using doses of 0.10 mmol and 0.25 mmol at 3T, and particularly the utility of reducing the dose to 0.10 mmol at 3T may be further explored in later assessments. It should also be noted that we at this stage do not adjust intrathecal dose for specific patient characteristics, such as age, height, or weight. Such adjustments seem meaningful for further dose optimization, and preferably dose reduction. Furthermore, the present data included both individuals with "possible" and "probable" iNPH. Theoretically, there might be differences between these diagnosis sub-categories. However, the one aspect differentiating these categories are the demonstration of normal CSF pressure. It is unlikely that any of our

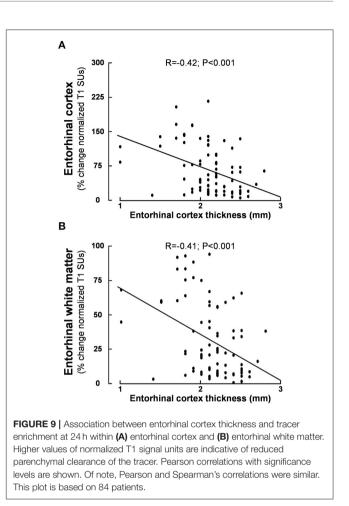

individuals with "possible" iNPH had non-recognized high CSF pressure (i.e., high-pressure hydrocephalus). In addition, the current classification has limitations making distinct differentiation between the possible and probable categories difficult (87).

CONCLUSIONS

Intrathecal gadobutrol can be utilized to trace extra-vascular molecular clearance from the brain and CSF and provide diagnostic information about impaired CSF flow at the brain surface in parallel. A dose of 0.25 mmol maintains adequate diagnostic information about dynamic CSF flow biomarkers (i.e., ventricular reflux grade and glymphatic enhancement) at 1.5T and improves the safety margin compared to 0.50 mmol. A dose of 0.10 mmol was considered insufficient at 1.5T MRI because of too low enrichment in CSF at a vertex and too low glymphatic enhancement in the cerebral cortex and subcortical white matter. Utility of 0.10 mmol at 3T remains to be determined. Strong reflux of tracer to ventricles (grades 3–4) characterizes patients with iNPH, with redirection of CSF flow toward ventricles accompanied with ventricular tracer enrichment. Tracer enrichment at the vertex is slow, with a

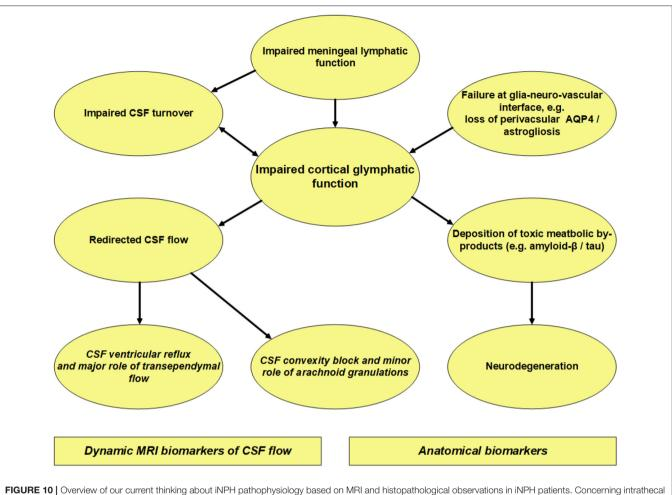

FIGURE 10 Overview of our current thinking about iNPH pathophysiology based on MRI and histopathological observations in iNPH patients. Concerning intrathecal contrast-enhanced MRI, the contrast agent serves as a tracer within the extra-vascular compartment. This MRI modality showed delayed clearance of tracer from the cerebral cortex (24, 26, 27), which may indicate impaired glymphatic function. Moreover, iNPH demonstrated delayed clearance of tracer from CSF (24, 26) indicative of impaired CSF turnover. Enrichment of tracer in the cerebral cortex was strongly correlated with enrichment in nearby subarachnoid CSF space (24, 26), suggesting that glymphatic clearance heavily depends on molecular clearance from CSF. Histopathological studies in iNPH at cortex show astrogliosis, loss of perivascular AQP4, blood-brain barrier dysfunction, and mitochondrial abnormality (77–81), all of which may affect perivascular solute transport and thereby impair glymphatic function. A typical finding in iNPH is limited and protracted tracer enrichment at cerebral convexity with a peak at 24 h (24), much later than peak concentration in blood (59). This indicates that clearance of tracer from arachnoid granulations to the superior sagittal sinus plays a minor role, though this has traditionally been considered the major efflux route (60). On the other hand, iNPH is characterized by marked tracer reflux to ventricles (grades 3–4) (17, 18), indicative of redistribution of CSF flow to ventricles. Possibly, reversed aqueductal flow with trans-ependymal transport of CSF and further resorption of water through capillary walls may be important in iNPH. We suggest that the meningeal lymphatic and meningeal lymphatic clearance failure may underlie the deposition of amyloid-β and tau in iNPH (19), and signs of neurodegeneration shown as entorhinal cortex thinning and higher grades of Schelten's MTA and Fazekas scores (18, 26).

peak at 48 h, indicating CSF clearance to occur mainly along other pathways than arachnoid granulations. The degree of glymphatic tracer enrichment within the cerebral cortex and subcortical white matter correlates strongly with enrichment within nearby CSF. In particular, we show that this is the case for the entorhinal cortex, which degenerates early in dementia, and where reduced tracer clearance is previously shown to be associated with reduced thickness.

DATA AVAILABILITY STATEMENT

The raw data supporting the conclusions of this article will be made available by the authors, without undue reservation.

ETHICS STATEMENT

The studies involving human participants were reviewed and approved by the Regional Committee for Medical and Health Research Ethics (REK) of Health Region South-East, Norway (2015/96). The patients/participants provided their written informed consent to participate in this study.

AUTHOR CONTRIBUTIONS

PE and GR: conceptualization and design. AL, ØG, BN, and RS: intrathecal injection procedure. ÅH-K, GL, and SV:

data management. PE, AP, LV, and GR: data analysis. PE: writing—original draft, supervision and administration, and correspondence and material requests. PE, AL, ÅH-K, ØG, BN, RS, GL, SV, AP, LV, and GR: review and editing and approval of the final manuscript. All authors contributed to the article and approved the submitted version.

REFERENCES

- Halperin JJ, Kurlan R, Schwalb JM, Cusimano MD, Gronseth G, Gloss D. Practice guideline: Idiopathic normal pressure hydrocephalus: Response to shunting and predictors of response: Report of the Guideline Development, Dissemination, and Implementation Subcommittee of the American Academy of Neurology. *Neurology.* (2015) 85:2063–71. doi: 10.1212/WNL.00000000002193
- Relkin N, Marmarou A, Klinge P, Bergsneider M, Black PM. Diagnosing idiopathic normal-pressure hydrocephalus. *Neurosurgery.* (2005) 57:S4– 16. doi: 10.1227/01.NEU.0000168185.29659.C5
- Nakajima M, Yamada S, Miyajima M, Ishii K, Kuriyama N, Kazui H, et al. Guidelines for management of idiopathic normal pressure hydrocephalus (third edition): endorsed by the Japanese Society of Normal Pressure Hydrocephalus. *Neurol Med Chir (Tokyo).* (2021) 61:63– 97. doi: 10.2176/nmc.st.2020-0292
- Marmarou A, Bergsneider M, Klinge P, Relkin N, Black PM. The value of supplemental prognostic tests for the preoperative assessment of idiopathic normal-pressure hydrocephalus. *Neurosurgery*. (2005) 57:S17– 28. doi: 10.1227/01.NEU.0000168184.01002.60
- Eide PK, Sorteberg W. Diagnostic intracranial pressure monitoring and surgical management in idiopathic normal pressure hydrocephalus: a 6-year review of 214 patients. *Neurosurgery.* (2010) 66:80– 91. doi: 10.1227/01.NEU.0000363408.69856.B8
- Marmarou A, Young HF, Aygok GA, Sawauchi S, Tsuji O, Yamamoto T, et al. Diagnosis and management of idiopathic normal-pressure hydrocephalus: a prospective study in 151 patients. *J Neurosurg.* (2005) 102:987– 97. doi: 10.3171/jns.2005.102.6.0987
- Qvarlander S, Malm J, Eklund A, CSF. dynamic analysis of a predictive pulsatility-based infusion test for normal pressure hydrocephalus. *Med Biol Eng Comput.* (2014) 52:75–85. doi: 10.1007/s11517-013-1110-1
- Thavarajasingam SG, El-Khatib M, Rea M, Russo S, Lemcke J, Al-Nusair L, et al. Clinical predictors of shunt response in the diagnosis and treatment of idiopathic normal pressure hydrocephalus: a systematic review and meta-analysis. *Acta Neurochir (Wien)*. (2021) 163:2641– 72. doi: 10.1007/s00701-021-04922-z
- Toma AK, Papadopoulos MC, Stapleton S, Kitchen ND, Watkins LD. Systematic review of the outcome of shunt surgery in idiopathic normal-pressure hydrocephalus. *Acta Neurochir (Wien)*. (2013) 155:1977–80. doi: 10.1007/s00701-013-1835-5
- Golz L, Ruppert FH, Meier U, Lemcke J. Outcome of modern shunt therapy in patients with idiopathic normal pressure hydrocephalus 6 years postoperatively. J Neurosurg. (2014) 121:771–5. doi: 10.3171/2014.6.JNS131211
- Eide PK, Sorteberg W. Outcome of surgery for idiopathic normal pressure hydrocephalus: Role of preoperative static and pulsatile intracranial pressure. *World Neurosurg.* (2016) 86:186–93. doi: 10.1016/j.wneu.2015.09.067
- Andersson J, Rosell M, Kockum K, Lilja-Lund O, Soderstrom L, Laurell K. Prevalence of idiopathic normal pressure hydrocephalus: a prospective, population-based study. *PLoS ONE.* (2019) 14:e0217705. doi: 10.1371/journal.pone.0217705
- Jaraj D, Rabiei K, Marlow T, Jensen C, Skoog I, Wikkelso C. Prevalence of idiopathic normal-pressure hydrocephalus. *Neurology*. (2014) 82:1449– 54. doi: 10.1212/WNL.00000000000342
- Jaraj D, Wikkelso C, Rabiei K, Marlow T, Jensen C, Ostling S, et al. Mortality and risk of dementia in normal-pressure hydrocephalus: a population study. *Alzheimer's Dementia*. (2017) 13:850–7. doi: 10.1016/j.jalz.2017.01.013

FUNDING

This work was supported by grants from Health South-East, Norway (Grants 2020068), and from the Department of neurosurgery and The Intervention Centre, Oslo University hospital-Rikshospitalet, Oslo, Norway.

- Andrén K, Wikkelsø C, Sundström N, Israelsson H, Agerskov S, Laurell K, et al. Survival in treated idiopathic normal pressure hydrocephalus. *J Neurol.* (2020) 267:640–8. doi: 10.1007/s00415-019-09598-1
- 16. Agerskov S, Wallin M, Hellstrom P, Ziegelitz D, Wikkelso C, Tullberg M. Absence of disproportionately enlarged subarachnoid space hydrocephalus, a sharp callosal angle, or other morphologic mri markers should not be used to exclude patients with idiopathic normal pressure hydrocephalus from shunt surgery. *AJNR Am J Neuroradiol.* (2019) 40:74–9. doi: 10.3174/ajnr.A5910
- Eide PK, Valnes LM, Lindstrøm EK, Mardal KA, Ringstad G. Direction and magnitude of cerebrospinal fluid flow vary substantially across central nervous system diseases. *Fluids Barriers CNS*. (2021) 18:1– 18. doi: 10.1186/s12987-021-00251-6
- Eide PK, Pripp AH, Ringstad G. Magnetic resonance imaging biomarkers of cerebrospinal fluid tracer dynamics in idiopathic normal pressure hydrocephalus. *Brain Commun.* (2020) 2:1– 16. doi: 10.1093/braincomms/fcaa187
- Leinonen V, Koivisto AM, Savolainen S, Rummukainen J, Tamminen JN, Tillgren T, et al. Amyloid and tau proteins in cortical brain biopsy and Alzheimer's disease. *Ann Neurol.* (2010) 68:446–53. doi: 10.1002/ana.22100
- Libard S, Alafuzoff I. Alzheimer's disease neuropathological change and loss of matrix/neuropil in patients with idiopathic Normal Pressure Hydrocephalus, a model of Alzheimer's disease. Acta Neuropathologica Commun. (2019) 7:3. doi: 10.1186/s40478-019-0748-9
- Müller-Schmitz K, Krasavina-Loka N, Yardimci T, Lipka T, Kolman AGJ, Robbers S, et al. Normal pressure hydrocephalus associated with Alzheimer's Disease. *Ann Neurol.* (2020). doi: 10.1002/ana.25847
- Jawhar S, Wirths O, Bayer TA. Pyroglutamate amyloid-beta (Abeta): a hatchet man in Alzheimer disease. J Biol Chem. (2011) 286:38825– 32. doi: 10.1074/jbc.R111.288308
- 23. Iliff JJ, Wang M, Liao Y, Plogg BA, Peng W, Gundersen GA, et al. A paravascular pathway facilitates CSF flow through the brain parenchyma and the clearance of interstitial solutes, including amyloid beta. *Science Transl Med.* (2012) 4:147ra11. doi: 10.1126/scitranslmed.3003748
- Ringstad G, Vatnehol SAS, Eide PK. Glymphatic MRI in idiopathic normal pressure hydrocephalus. *Brain.* (2017) 140:2691– 705. doi: 10.1093/brain/awx191
- 25. Nedergaard M, Goldman SA. Glymphatic failure as a final common pathway to dementia. *Science*. (2020) 370:50–6. doi: 10.1126/science.abb8739
- Eide PK, Ringstad G. Delayed clearance of cerebrospinal fluid tracer from entorhinal cortex in idiopathic normal pressure hydrocephalus: a glymphatic magnetic resonance imaging study. J Cereb Blood Flow Metab. (2019) 39:1355– 68. doi: 10.1177/0271678X18760974
- Ringstad G, Valnes LM, Dale AM, Pripp AH, Vatnehol SS, Emblem KE, et al. Brain-wide glymphatic enhancement and clearance in humans assessed with MRI. JCI insight. (2018) 3:1–16. doi: 10.1172/jci.insight.121537
- Patel M, Atyani A, Salameh JP, McInnes M, Chakraborty S. Safety of intrathecal administration of gadolinium-based contrast agents: a systematic review and meta-analysis. *Radiology.* (2020) 297:75–83. doi: 10.1148/radiol.2020191373
- Kanal E. A Reality check on intrathecal gadolinium-based contrast agents. Radiology. (2020) 297:84–6. doi: 10.1148/radiol.2020202819
- Halvorsen M, Edeklev CS, Fraser-Green J, Lovland G, Vatnehol SAS, Gjertsen O, et al. Off-label intrathecal use of gadobutrol: safety study and comparison of administration protocols. *Neuroradiology*. (2021) 63:51– 61. doi: 10.1007/s00234-020-02519-4
- Edeklev CS, Halvorsen M, Lovland G, Vatnehol SAS, Gjertsen O, Nedregaard B, et al. Intrathecal use of gadobutrol for glymphatic mr imaging: prospective

safety study of 100 patients. AJNR Am J Neuroradiol. (2019) 40:1257-64. doi: 10.3174/ajnr.A6136

- Fischl B. FreeSurfer. Neuroimage. (2012) 62:774– 81. doi: 10.1016/j.neuroimage.2012.01.021
- Segonne F, Dale AM, Busa E, Glessner M, Salat D, Hahn HK, et al. A hybrid approach to the skull stripping problem in MRI. *Neuroimage*. (2004) 22:1060–75. doi: 10.1016/j.neuroimage.2004.03.032
- 34. Fischl B, Salat DH, Busa E, Albert M, Dieterich M, Haselgrove C, et al. Whole brain segmentation: automated labeling of neuroanatomical structures in the human brain. *Neuron.* (2002) 33:341–55. doi: 10.1016/S0896-6273(02)00569-X
- Fischl B, Salat DH, van der Kouwe AJ, Makris N, Segonne F, Quinn BT, et al. Sequence-independent segmentation of magnetic resonance images. *Neuroimage*. (2004) 23 Suppl 1:S69–84. doi: 10.1016/j.neuroimage.2004.07.016
- Reuter M, Schmansky NJ, Rosas HD, Fischl B. Within-subject template estimation for unbiased longitudinal image analysis. *Neuroimage*. (2012) 61:1402–18. doi: 10.1016/j.neuroimage.2012.02.084
- Eide PK, Vinje V, Pripp AH, Mardal KA, Ringstad G. Sleep deprivation impairs molecular clearance from the human brain. *Brain.* (2021) 144:863– 74. doi: 10.1093/brain/awaa443
- Ringstad G, Eide PK. Cerebrospinal fluid tracer efflux to parasagittal dura in humans. Nat Commun. (2020) 11:1–9. doi: 10.1038/s41467-019-14195-x
- Brix MK, Westman E, Simmons A, Ringstad GA, Eide PK, Wagner-Larsen K, et al. The Evans' Index revisited: New cut-off levels for use in radiological assessment of ventricular enlargement in the elderly. *Eur J Radiol.* (2017) 95:28–32. doi: 10.1016/j.ejrad.2017.07.013
- Virhammar J, Laurell K, Cesarini KG, Larsson EM. The callosal angle measured on MRI as a predictor of outcome in idiopathic normal-pressure hydrocephalus. *J Neurosurg.* (2014) 120:178–84. doi: 10.3171/2013.8.JNS13575
- Hashimoto M, Ishikawa M, Mori E, Kuwana N. Diagnosis of idiopathic normal pressure hydrocephalus is supported by MRI-based scheme: a prospective cohort study. *Cerebrospinal Fluid Res.* (2010) 7:18. doi: 10.1186/1743-8454-7-18
- 42. Scheltens P, Leys D, Barkhof F, Huglo D, Weinstein HC, Vermersch P, et al. Atrophy of medial temporal lobes on MRI in "probable" Alzheimer's disease and normal ageing: diagnostic value and neuropsychological correlates. J Neurol Neurosurg Psychiatry. (1992) 55:967–72. doi: 10.1136/jnnp.55.10.967
- Fazekas F, Barkhof F, Wahlund LO, Pantoni L, Erkinjuntti T, Scheltens P, et al. CT and MRI rating of white matter lesions. *Cerebrovasc Dis.* (2002) 13 Suppl 2:31–6. doi: 10.1159/000049147
- 44. Kanda T, Ishii K, Kawaguchi H, Kitajima K, Takenaka D. High signal intensity in the dentate nucleus and globus pallidus on unenhanced T1-weighted MR images: relationship with increasing cumulative dose of a gadolinium-based contrast material. *Radiology*. (2014) 270:834–41. doi: 10.1148/radiol.13131669
- 45. Naganawa S, Ito R, Kawai H, Taoka T, Yoshida T, Sone M. Confirmation of Age-dependence in the Leakage of Contrast Medium around the Cortical Veins into Cerebrospinal Fluid after Intravenous Administration of Gadolinium-based Contrast Agent. *Magn Reson Med Sci.* (2020). doi: 10.2463/mrms.mp.2019-0182
- Nehra AK, McDonald RJ, Bluhm AM, Gunderson TM, Murray DL, Jannetto PJ, et al. Accumulation of gadolinium in human cerebrospinal fluid after gadobutrol-enhanced MR imaging: a prospective observational cohort study. *Radiology*. (2018) 288:416–23. doi: 10.1148/radiol.2018171105
- Berger F, Kubik-Huch RA, Niemann T, Schmid HR, Poetzsch M, Froehlich JM, et al. Gadolinium distribution in cerebrospinal fluid after administration of a gadolinium-based MR contrast agent in humans. *Radiology*. (2018) 288:703–9. doi: 10.1148/radiol.2018171829
- Jost G, Frenzel T, Lohrke J, Lenhard DC, Naganawa S, Pietsch H. Penetration and distribution of gadolinium-based contrast agents into the cerebrospinal fluid in healthy rats: a potential pathway of entry into the brain tissue. *Eur Radiol.* (2017) 27:2877–85. doi: 10.1007/s00330-016-4654-2
- Cao D, Kang N, Pillai JJ, Miao X, Paez A, Xu X, et al. Fast whole brain MR imaging of dynamic susceptibility contrast changes in the cerebrospinal fluid (cDSC MRI). *Magn Reson Med.* (2020). doi: 10.1002/mrm. 28389

- Ringstad G, Emblem KE, Eide PK. Phase-contrast magnetic resonance imaging reveals net retrograde aqueductal flow in idiopathic normal pressure hydrocephalus. *J Neurosurg.* (2016) 124:1850–7. doi: 10.3171/2015.6.JNS15496
- Lindstrom EK, Ringstad G, Mardal KA, Eide PK. Cerebrospinal fluid volumetric net flow rate and direction in idiopathic normal pressure hydrocephalus. *NeuroImage Clin.* (2018) 20:731– 41. doi: 10.1016/j.nicl.2018.09.006
- Penn RD, Basati S, Sweetman B, Guo X, Linninger A. Ventricle wall movements and cerebrospinal fluid flow in hydrocephalus. J Neurosurg. (2011) 115:159–64. doi: 10.3171/2010.12.JNS10926
- Baledent O, Gondry-Jouet C, Meyer ME, De Marco G, Le Gars D, Henry-Feugeas MC, et al. Relationship between cerebrospinal fluid and blood dynamics in healthy volunteers and patients with communicating hydrocephalus. *Invest Radiol.* (2004) 39:45–55. doi: 10.1097/01.rli.0000100892.87214.49
- 54. Bateman GA, Brown KM. The measurement of CSF flow through the aqueduct in normal and hydrocephalic children: from where does it come, to where does it go? *Childs Nerv Syst.* (2012) 28:55–63. doi: 10.1007/s00381-011-1617-4
- 55. Kim DS, Choi JU, Huh R, Yun PH, Kim DI. Quantitative assessment of cerebrospinal fluid hydrodynamics using a phasecontrast cine MR image in hydrocephalus. *Childs Nerv Syst.* (1999) 15:461–7. doi: 10.1007/s003810050440
- Yin LK, Zheng JJ, Zhao L, Hao XZ, Zhang XX, Tian JQ, et al. Reversed aqueductal cerebrospinal fluid net flow in idiopathic normal pressure hydrocephalus. *Acta Neurol Scand.* (2017). doi: 10.1111/ane.12750
- Eide PK, Valnes LM, Pripp AH, Mardal KA, Ringstad G. Delayed clearance of cerebrospinal fluid tracer from choroid plexus in idiopathic normal pressure hydrocephalus. J Cereb Blood Flow Metab. (2020) 40:1849– 58. doi: 10.1177/0271678X19874790
- Yamada S, Ishikawa M, Yamamoto K. Optimal diagnostic indices for idiopathic normal pressure hydrocephalus based on the 3D quantitative volumetric analysis for the cerebral ventricle and subarachnoid space. *AJNR Am J Neuroradiol.* (2015) 36:2262–9. doi: 10.3174/ajnr.A4440
- Eide PK, Mariussen E, Uggerud H, Pripp AH, Lashkarivand A, Hassel B, et al. Clinical application of intrathecal gadobutrol for assessment of cerebrospinal fluid tracer clearance to blood. *JCI insight*. (2021). doi: 10.1172/jci.insight.147063
- Brinker T, Stopa E, Morrison J, Klinge P, A. new look at cerebrospinal fluid circulation. *Fluids Barriers CNS*. (2014) 11:10. doi: 10.1186/2045-8118-11-10
- Cheng KT. Gadobutrol. Molecular Imaging and Contrast Agent Database (MICAD) Bethesda (MD): National Center for Biotechnology Information (US) (2004).
- Iliff JJ, Chen MJ, Plog BA, Zeppenfeld DM, Soltero M, Yang L, et al. Impairment of glymphatic pathway function promotes tau pathology after traumatic brain injury. J Neurosci. (2014) 34:16180–93. doi: 10.1523/JNEUROSCI.3020-14.2014
- Sakono M, Zako T. Amyloid oligomers: formation and toxicity of Abeta oligomers. FEBS J. (2010) 277:1348–58. doi: 10.1111/j.1742-4658.2010.07568.x
- 64. Chai AB, Leung GKF, Callaghan R, Gelissen IC. P-glycoprotein: a role in the export of amyloid-beta in Alzheimer's disease? *FEBS J.* (2020) 287:612–25. doi: 10.1111/febs.15148
- Rissman RA, Trojanowski JQ, Shaw LM, Aisen PS. Longitudinal plasma amyloid beta as a biomarker of Alzheimer's disease. J Neural Transm (Vienna). (2012) 119:843–50. doi: 10.1007/s00702-012-0772-4
- Moser MB, Rowland DC, Moser EI. Place cells, grid cells, and memory. Cold Spring Harb Perspect Biol. (2015) 7:a021808. doi: 10.1101/cshperspect.a021808
- Fyhn M, Molden S, Witter MP, Moser EI, Moser MB. Spatial representation in the entorhinal cortex. *Science*. (2004) 305:1258– 64. doi: 10.1126/science.1099901
- Hafting T, Fyhn M, Molden S, Moser MB, Moser EI. Microstructure of a spatial map in the entorhinal cortex. *Nature*. (2005) 436:801– 6. doi: 10.1038/nature03721
- Hyman BT, Van Hoesen GW, Damasio AR, Barnes CL. Alzheimer's disease: cell-specific pathology isolates the hippocampal formation. *Science*. (1984) 225:1168–70. doi: 10.1126/science.6474172

- Pennanen C, Kivipelto M, Tuomainen S, Hartikainen P, Hanninen T, Laakso MP, et al. Hippocampus and entorhinal cortex in mild cognitive impairment and early AD. *Neurobiol Aging*. (2004) 25:303– 10. doi: 10.1016/S0197-4580(03)00084-8
- Velayudhan L, Proitsi P, Westman E, Muehlboeck JS, Mecocci P, Vellas B, et al. Entorhinal cortex thickness predicts cognitive decline in Alzheimer's disease. *J Alzheimer's Dis.* (2013) 33:755–66. doi: 10.3233/JAD-2012-121408
- Jessen F, Feyen L, Freymann K, Tepest R, Maier W, Heun R, et al. Volume reduction of the entorhinal cortex in subjective memory impairment. *Neurobiol Aging*. (2006) 27:1751–6. doi: 10.1016/j.neurobiolaging.2005.10.010
- Du AT, Schuff N, Amend D, Laakso MP, Hsu YY, Jagust WJ, et al. Magnetic resonance imaging of the entorhinal cortex and hippocampus in mild cognitive impairment and Alzheimer's disease. *J Neurol Neurosurg Psychiatry*. (2001) 71:441–7. doi: 10.1136/jnnp.71.4.441
- 74. Devanand DP, Pradhaban G, Liu X, Khandji A, De Santi S, Segal S, et al. Hippocampal and entorhinal atrophy in mild cognitive impairment: prediction of Alzheimer disease. *Neurology.* (2007) 68:828–36. doi: 10.1212/01.wnl.0000256697.20968.d7
- Thaker AA, Weinberg BD, Dillon WP, Hess CP, Cabral HJ, Fleischman DA, et al. Entorhinal cortex: antemortem cortical thickness and postmortem neurofibrillary tangles and amyloid pathology. *AJNR Am J Neuroradiol.* (2017) 38:961–5. doi: 10.3174/ajnr.A5133
- Valnes LM, Mitusch SK, Ringstad G, Eide PK, Funke SW, Mardal KA. Apparent diffusion coefficient estimates based on 24 hours tracer movement support glymphatic transport in human cerebral cortex. *Sci Rep.* (2020) 10:1–12. doi: 10.1038/s41598-020-66042-5
- Eide PK, Hansson HA. Blood-brain barrier leakage of blood proteins in idiopathic normal pressure hydrocephalus. *Brain Res.* (2020) 1727:1– 13. doi: 10.1016/j.brainres.2019.146547
- Hasan-Olive MM, Enger R, Hansson HA, Nagelhus EA, Eide PK. Loss of perivascular aquaporin-4 in idiopathic normal pressure hydrocephalus. *Glia*. (2019) 67:91–100. doi: 10.1002/glia.23528
- Hasan-Olive MM, Enger R, Hansson HA, Nagelhus EA, Eide PK. Pathological mitochondria in neurons and perivascular astrocytic endfeet of idiopathic normal pressure hydrocephalus patients. *Fluids Barriers CNS*. (2019) 16:1– 16. doi: 10.1186/s12987-019-0160-7
- Eide PK, Hansson HA. Astrogliosis and impaired aquaporin-4 and dystrophin systems in idiopathic normal pressure hydrocephalus. *Neuropathol Appl Neurobiol.* (2018) 44:474–90. doi: 10.1111/nan.12420
- 81. Eidsvaag VA, Hansson HA, Heuser K, Nagelhus EA, Eide PK. Brain capillary ultrastructure in idiopathic normal pressure hydrocephalus: relationship with

static and pulsatile intracranial pressure. J Neuropathol Exp Neurol. (2017) 76:1034–45. doi: 10.1093/jnen/nlx091

- Ma Q, Ineichen BV, Detmar M, Proulx ST. Outflow of cerebrospinal fluid is predominantly through lymphatic vessels and is reduced in aged mice. *Nat Commun.* (2017) 8:1434. doi: 10.1038/s41467-017-01484-6
- Zhou Y, Cai J, Zhang W, Gong X, Yan S, Zhang K, et al. Impairment of the glymphatic pathway and putative meningeal lymphatic vessels in the aging human. *Ann Neurol.* (2020) 87:357–69. doi: 10.1002/ana.25670
- 84. Da Mesquita S, Louveau A, Vaccari A, Smirnov I, Cornelison RC, Kingsmore KM, et al. Functional aspects of meningeal lymphatics in ageing and Alzheimer's disease. *Nature.* (2018) 560:185–91. doi: 10.1038/s41586-018-0368-8
- Louveau A, Plog BA, Antila S, Alitalo K, Nedergaard M, Kipnis J. Understanding the functions and relationships of the glymphatic system and meningeal lymphatics. J Clin Invest. (2017) 127:3210–9. doi: 10.1172/JCI90603
- Eide PK, Vatnehol SAS, Emblem KE, Ringstad G. Magnetic resonance imaging provides evidence of glymphatic drainage from human brain to cervical lymph nodes. *Sci Rep.* (2018) 8:7194. doi: 10.1038/s41598-018-25666-4
- Andersson J, Rosell M, Kockum K, Soderstrom L, Laurell K. Challenges in diagnosing normal pressure hydrocephalus: evaluation of the diagnostic guidelines. *eNeurologicalSci.* (2017) 7:27–31. doi: 10.1016/j.ensci.2017.04.002

Conflict of Interest: The authors declare that the research was conducted in the absence of any commercial or financial relationships that could be construed as a potential conflict of interest.

Publisher's Note: All claims expressed in this article are solely those of the authors and do not necessarily represent those of their affiliated organizations, or those of the publisher, the editors and the reviewers. Any product that may be evaluated in this article, or claim that may be made by its manufacturer, is not guaranteed or endorsed by the publisher.

Copyright © 2022 Eide, Lashkarivand, Hagen-Kersten, Gjertsen, Nedregaard, Sletteberg, Løvland, Vatnehol, Pripp, Valnes and Ringstad. This is an open-access article distributed under the terms of the Creative Commons Attribution License (CC BY). The use, distribution or reproduction in other forums is permitted, provided the original author(s) and the copyright owner(s) are credited and that the original publication in this journal is cited, in accordance with accepted academic practice. No use, distribution or reproduction is permitted which does not comply with these terms.